

**Ye.O. Rudenko<sup>1,2</sup>, D.Yu. Krivchenya<sup>2</sup>, I.I. Shulzhyk<sup>1,2</sup>**

## Results of diaphragm agenesis repair

<sup>1</sup>Bogomolets National Medical University, Kyiv, Ukraine

<sup>2</sup>National Children's Specialized Hospital «OHMATDYT», Kyiv, Ukraine

Modern Pediatrics. Ukraine. (2024). 7(143): 46-52. doi: 10.15574/SP.2024.7(143).4652

**For citation:** Rudenko YeO, Krivchenya DYU, Shulzhyk II. (2024). Results of diaphragm agenesis repair. Modern Pediatrics. Ukraine. 7(143): 46-52. doi: 10.15574/SP.2024.7(143).4652.

**Aim:** assessment of short-term outcomes in children after diaphragmatic agenesis repair and selection of the optimal method for defect repair.

**Materials and methods.** This study involved 10 newborns with congenital diaphragmatic hernia (type D) who underwent surgery in one hospital between 2000 and 2023, followed by an assessment of complications, mortality, and the effectiveness of the thoracalization concept of the abdominal cavity.

**Results.** There were 6 (60%) male patients and 4 (40%) female patients. Right-sided diaphragmatic dome agenesis was diagnosed in 2 (20%) children and left-sided in 8 (80%). Early total mortality in this group was 60%. The surgical approach for treatment was thoracotomy in 80% (n=8) of cases, and in 2 (20%) cases transverse subcostal laparotomy was chosen. All diaphragmatic agenesis repairs were performed using patches (mostly made of polytetrafluoroethylene), with 8 of them applying the principle of thoracalization of the abdominal cavity. Indications for re-operations in our group included hernia recurrence – 2 cases (in one patient at 6 and 15 months) and intestinal obstruction caused by malrotation – 1 case.

**Conclusions.** Patients with diaphragmatic agenesis have higher mortality compared to the group with small and medium defects. The size of the diaphragmatic defect is an independent prognostic factor and may serve as a marker for the degree of pulmonary hypoplasia and pulmonary hypertension. The optimal method of surgical treatment is diaphragmatic repair using a synthetic polytetrafluoroethylene patch with thoracalization of the abdominal cavity.

The study was carried out in accordance with the principles of the Declaration of Helsinki. The study protocol was approved by the Local Ethical Committee of these institutions. The informed consent of the children's parents was obtained for the research.

No conflict of interests was declared by the authors.

**Keywords:** congenital diaphragmatic hernia, diaphragm agenesis, recurrence, thoracalization, polytetrafluoroethylene.

## Результати корекції агенезії діафрагми

Є.О. Руденко<sup>1,2</sup>, Д.Ю. Кривченя<sup>1</sup>, І.І. Шулжик<sup>1,2</sup>

<sup>1</sup>Національний медичний університет імені О.О. Богомольця, м. Київ, Україна

<sup>2</sup>Національна дитяча спеціалізована лікарня «ОХМАТДИТ», м. Київ, Україна

**Мета:** оцінка короткострокових результатів у дітей після хірургічної корекції агенезії діафрагми та вибір оптимального методу для корекції дефекту.

**Матеріали та методи.** У дослідженні взяло участь 10 новонароджених із вродженою діафрагмальною грижею (тип D), які пройшли хірургічне лікування в одній лікарні в період з 2000 по 2023 рік, з подальшою оцінкою ускладнень, летальності та ефективності концепції торакалізації черевної порожнини.

**Результати.** Хлопчиків-пацієнтів було 6 (60%), дівчат – 4 (40%). Агенезія правого купола діафрагми була діагностована у 2 (20%) пацієнтів, лівого – у 8 (80%). Рання загальна смертність у цій групі становила 60%. Хірургічна корекція здебільшого виконувалась через торакотомію у 80% (n=8) випадків, а у 2 (20%) випадках використовувалася поперечна підреберна лапаротомія. Всі операції з корекції агенезії діафрагми виконувалися із застосуванням латок (переважно з політетрафторетилу), причому у 8 випадках застосовувався принцип торакалізації черевної порожнини. Показаннями до повторних операцій у нашій групі були рецидив грижі – 2 випадки (в одного пацієнта на 6-му та 15-му місяцях) і кишкова непрохідність, спричинена мальотацією – 1 випадок.

**Висновки.** Пацієнти з агенезією діафрагми мають вищу смертність порівняно з групою із малими та середніми дефектами. Розмір дефекту діафрагми є незалежним прогностичним фактором і може слугувати маркером ступеня гіпоплазії легень та легеневої гіпертензії. Оптимальним методом хірургічного лікування є відновлення діафрагми із застосуванням синтетичної латки з політетрафторетилу та торакалізації черевної порожнини.

Дослідження виконано відповідно до принципів Гельсінської декларації. Протокол дослідження затверджено Локальним етичним комітетом цих закладів. Батьки дітей надали інформовану згоду на участь у дослідженні.

Автори заявляють про відсутність конфлікту інтересів.

**Ключові слова:** вроджена діафрагмальна грижа, агенезія діафрагми, рецидив, торакалізація, політетрафторетилен.

## Introduction

Congenital diaphragmatic hernia (CDH), despite significant advances in prenatal diagnostics and intensive care, remains one of the leading causes of mortality and high morbidity in newborns [6,7]. Over the past 20 years, there has been a positive trend in the survival of children with corrected CDH; however, the mor-

tality rate, depending on the hospital, remains quite high, ranging from 20% to 40% [20]. For comparison, in the 1980s, the mortality rate was approximately 50% [16,17].

Since the 1990s, there has been an increase in the use of advanced treatment methods such as fetoscopic endoluminal tracheal occlusion (FETO), extracorporeal membrane oxygenation (ECMO), high-frequency oscillatory ventilation and inhaled

nitric oxide for the management of CDH. The use of these techniques not only stabilized the condition of children with CDH during the preoperative period but also supported them postoperatively, thereby increasing the survival rate. However, not all authors agree with this assertion as some of the aforementioned methods have a traumatic effect and lack reliable evidence of benefit [21,23,28].

The survival rate of children with large defects, especially with agenesis (type D), is significantly lower, at 40–60%, compared to the group of patients with smaller defects. Additionally, in this group, there is a significantly higher percentage of recurrences and complications associated with CDH, which remains a challenge at present [5,9,25].

**The aim** of the study is an assessment of short-term outcomes in children after diaphragmatic agenesis repair and the selection of the optimal method for defect repair.

### Materials and methods of the study

A retrospective analysis of surgical repair of CDH was conducted in 120 children from the high-risk group, who were treated at the National Children's Hospital «OHMATDYT» between 2000 and 2023. Preoperative preparation and subsequent treatment in the intensive care unit involved the use of a ventilation strategy (allowing hypercapnia, hyperoxia, hyperventilation), surfactant administration, intravenous vasodilators, neuromuscular blockade, and sedation.

According to the conducted analysis, 10 newborns diagnosed with diaphragmatic agenesis were included in the subsequent study. The type of the diaphragmatic defect was determined by the surgeon during the operation and was coded as «agenesis» or type D if the entire half of the diaphragm or a significant portion of it was absent (with a narrow short muscular rim mostly in the cartilaginous part of the ribs) and repair required fixation of the patch between the ribs from the front and back. Surgical repair of CDH was performed through a thoracic approach. The operation involved reducing the organs into the abdominal cavity and a repair of the diaphragmatic defect with the formation of a neo-dome without tension, which was achieved by closing it with a patch (tutoplast pericardium + polypropylene mesh, medical polytetrafluoroethylene (PTFE)) with thoracalization of the abdominal cavity.

Further patient assessment included assessment of physical development, and conducting X-rays to

determine the presence of recurrence or other associated anomalies.

### Results of the study

There were 120 children with CDH operated in our hospital within the period from 2000 to 2023. Among them, left-sided CDH predominated, accounting for 80.8% (n=97), while right-sided CDH accounted for 16.7% (n=20) and 2.5% (n=3) were bilateral. In cases of left-sided CDH, 23 patients died in the postoperative period (mortality rate of 23.7%) while in cases of right-sided CDH, 12 patients died (mortality rate of 60%). The overall early postoperative mortality in this group (excluding type D) was 27.2%.

Agenesis of the diaphragmatic dome (type D) was diagnosed in 10 (8,1%) patients. There were 6 (60%) male patients and 4 (40%) female patients. Right-sided agenesis was diagnosed in 2 (20%) children, while left-sided agenesis was found in 8 (80%) children. The average birth weight of the infants was  $3063.3 \pm 393$  g (ranging from 1780 g to 4800 g). There were no children with very low or extremely low birth weights.

Surgical management was primarily conducted through thoracotomy in the majority of cases, accounting for 80% (n=8), while in 2 (20%) cases a transverse subcostal laparotomy was chosen. All repairs of diaphragmatic agenesis were performed using the following patches: Gor-Tex (n=1), Tutoplast pericardium (n=1), Tutoplast pericardium + polypropylene mesh in a 'sandwich' configuration (n=1), and PTFE (n=7).

Despite the advancement in surgical techniques, a certain percentage of patients still require reoperations, especially in the group with diaphragmatic agenesis. Indications for reoperations in our cohort were found in 2 patients and included hernia recurrence 2 episodes in one patient at the age of 6 and 15 months) and intestinal obstruction caused by malrotation in another patient.

The repair of the diaphragmatic agenesis in 8 patients was performed using the thoracalization concept of the abdominal cavity. This involved thoracotomy access, closing the diaphragmatic defect with a synthetic patch and segmental cephalad translocation of the neo-dome, thereby increasing the volume of the abdominal cavity and decreasing the volume of the semi-empty pleural cavity. This results in the prevention of barotrauma injury of hypoplastic ipsilateral lung, prevention of abdominal



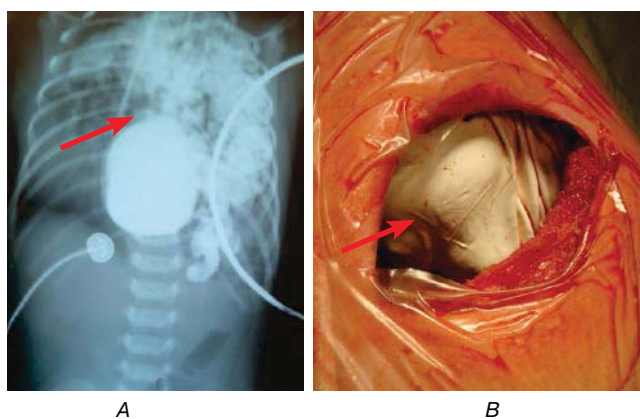

**Fig. 1.** Chest and abdominal X-ray with gastrography of patient G.: A – 1 day old with agenesis of the left diaphragmatic dome. Contrasted loops of the intestine and stomach are located in the left hemithorax, the left diaphragmatic dome is not visualized and there is mediastinal shift to the right; B – a neo-dome formed using a PTFE patch (intraoperative photo)



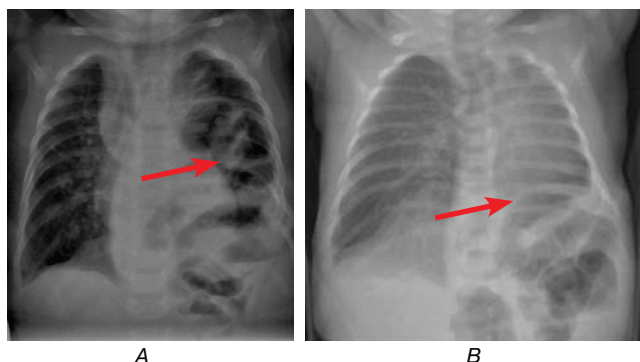

**Fig. 2.** X-ray of patient G., 6 months old: A – recurrence of left-sided diaphragmatic hernia with bowel loops in the left hemithorax; B – X-ray taken on the 5th day after the surgery showing hypoplastic left lung with a neo-dome formed using thoracalization of the abdominal cavity principle

compartment syndrome, and no need for ventral hernia formation, reducing not only the degree of intraoperative trauma but also the risk of additional surgical interventions.

Early postoperative mortality in cases of agenesis of the right diaphragm dome was 50% (n=1), while in cases of left-sided agenesis 5 (62.5%) patients died. The overall mortality rate in this group is 60%.

We describe the short-term results of clinical observations after diaphragm agenesis repair in 2 newborn patients.

### Clinical case 1

Boy G., was born from I pregnancy by cesarean section at 38 weeks of gestation with a birth weight of 2520 grams. Apgar score was 7/7 scores. Prenatally, the diagnosis was not established. The postnatal condition was severe due to respiratory distress, resulting in intubation and mechanical ventilation. According to clinical and radiological data, the diag-

nosis of left-sided CDH was established. The child was transferred to our hospital for surgical treatment 12 hours after birth.

According to X-ray data, the left hemithorax contains the stomach, colon, intestinal loops, and the left lobe of the liver (Fig. 1A). Preoperative stabilization was carried out using a ventilator, preductal O<sub>2</sub> saturation was 95–99% at a FiO<sub>2</sub> of 65%.

On the second day of life, the infant underwent surgery for left-sided CDH. The surgical approach involved anterolateral thoracotomy at the level of the eighth intercostal space. The left lung was hypoplastic, consisting of two lobes measuring 2.5×3.5 cm. The left hemithorax contained both small and large intestines, the left lobe of the liver, stomach, and spleen. After stepwise reduction of the organs into the abdominal cavity, agenesis of the left diaphragmatic dome with a narrow muscular rim on the anterior surface was identified. The defect was repaired using a synthetic patch of PTFE measuring 8×7 cm forming a neo-dome and thoracalization of the abdominal cavity was performed (Fig. 1B).

In the postoperative period, the child's condition remained severe due to respiratory distress, although the patient's hemodynamics did not require support. The child was on conventional mechanical ventilation, and by the second postoperative day, the oxygen concentration was successfully reduced from 100% to 42% with pre- and post-ductal saturations ranging from 91% to 95%.

Subsequently, the child's condition gradually improved. Enteral nutrition was initiated on the 5<sup>th</sup> postoperative day with a gradual transition to age-appropriate volume. The child was extubated on the 22<sup>nd</sup> postoperative day and transferred to the newborn department for further care. The child was discharged from the hospital on the 39<sup>th</sup> postoperative day with slight asymmetry of the left half of the chest during breathing.

At the follow-up examination six months later, based on the radiological findings, the child was diagnosed with a recurrence of diaphragmatic hernia (Fig. 2A). During the surgery, there was a defect measuring 3×2 cm in the costovertebral area with a transverse colon and bowel loops present in the left hemithorax. The defect was repaired using an aortic valve (Dacron) with suturing to the prevertebral fascia and the PTFE patch in the posterolateral sector (Fig. 2B).

The patient was extubated on the second postoperative day and discharged from the hospital after 10 days.

The child subsequently developed according to age and at the follow-up examination one year and three months after the initial surgery based on radiological findings, a recurrent diaphragmatic hernia was detected. However, the child remained active, with no signs of respiratory distress (Fig. 3A).

Intraoperatively, a defect (detachment of the patch) was found in the region of the mediastinal organs (esophagus, aorta) and the costovertebral angle. Considering the complexity of the anatomical zone and the absence of a muscular rim on the posterior aspect, it was decided to close the defect using a pedicled autopericardial flap (Fig. 3B). The child was extubated on the first postoperative day and discharged from the hospital on 14<sup>th</sup> postoperative day.

Throughout the 5-year follow-up period, the physical and intellectual development of the child corresponded to age-appropriate parameters, and no pathology of the respiratory system organs was detected.

### Clinical case 2

*Boy C.*, was born from the II pregnancy by cesarean section at 37 weeks of gestation with a birth weight of 3260 grams. Apgar score was 5/7 scores. The diagnosis of the right-sided CDH was established prenatally at 36 weeks. He was intubated in the delivery room and after stabilization transferred to our center.

The diagnosis of right-sided CDH was confirmed by chest radiography (Fig. 4A). On the second day of life, surgical treatment of the CDH was performed. The approach involved a right-sided thoracotomy at the seventh intercostal space. The right hemithorax contained the right lobe of the liver, small intestine, and right segment of the colon. Upon revision, the right diaphragmatic dome was absent. Only a narrow muscular rim up to 4 cm in length was present along the anterior-medial surface. After the reduction of the organs into the abdominal cavity, repair of the diaphragmatic agenesis was performed using a PTFE patch measuring 8×8 cm to form a tension-free neodiaphragm (Fig. 4B).

The postoperative management was severe, accompanied by respiratory failure against the background of pulmonary hypertension, requiring



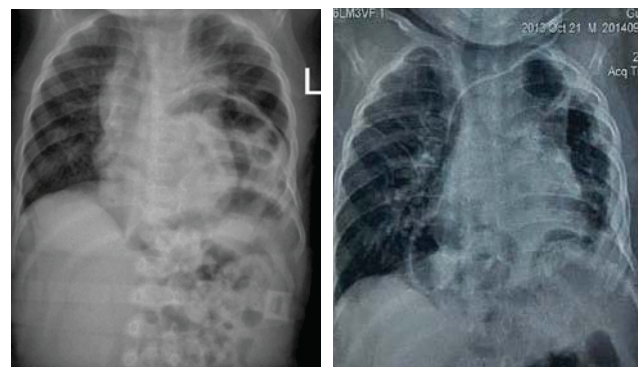

**Fig. 3.** X-ray of *patient G.*, 1 year and 3 months old: A – recurrent left-sided diaphragmatic hernia; B – follow-up X-ray taken on the 5th day after the surgery showing hypoplastic left lung with a neo-dome formed using thoracalization of the abdominal cavity principle



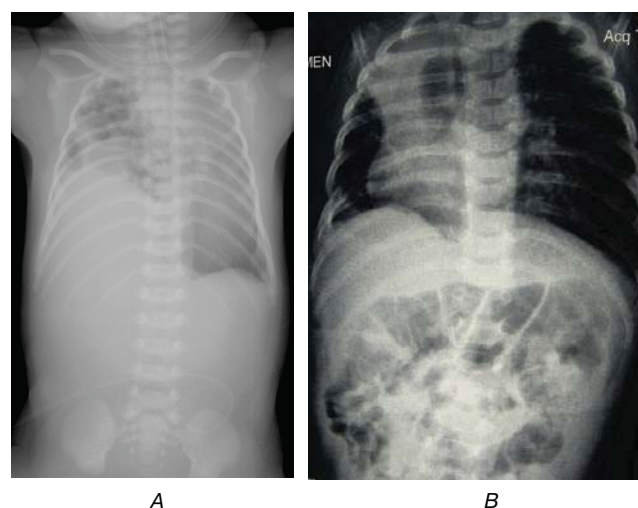

**Fig. 4.** X-ray of the chest and abdomen of *patient C.*, 1 day old with right-sided CDH: A – the right diaphragmatic dome is not visualized and the mediastinum is shifted to the left; B – X-ray taken on the 4th day after the surgery showing the right lung is significantly hypoplastic and the mediastinum is now shifted to the center, a new dome on the right is segmentally higher

high-frequency mechanical ventilation, as well as the use of dopamine and dobutamine to compensate for hemodynamics.

On the 15<sup>th</sup> postoperative day, the child underwent a re-preoperation due to intestinal obstruction. Adhesiolysis was performed to correct the malrotation. Subsequently, the postoperative period proceeded without complications. The child was extubated on the 30<sup>th</sup> postoperative day and discharged on the 45<sup>th</sup> day. The further development of the child was within normal physiological parameters.

Follow-up investigation within five postoperative years demonstrated an increase in the volume of the hypoplastic right lung with gradual normalization of the position of the mediastinum.

Follow-up observation of both children over a period of 7 years demonstrates normal physical and intellectual development.

### Discussion

CDH remains a significant cause of neonatal mortality despite numerous advancements in intensive care. However, the application of modern therapeutic approaches has led to some improvement in these outcomes [3,10]. These approaches include ECMO, exogenous surfactant, inhaled nitric oxide (iNO), and high-frequency ventilation. Nonetheless, according to some authors, certain methods may lack proven benefits and could even be detrimental, potentially worsening survival rates or proving ineffective [6,13,22].

One of the key factors determining the survival of patients with congenital diaphragmatic hernia (CDH) is the degree of lung hypoplasia and pulmonary hypertension. However, the methods for preoperative assessment of lung hypoplasia often lack consistent effectiveness. Many hospitals use criteria such as preductal arterial  $\text{PaO}_2$  or  $\text{PaCO}_2$  levels, as a significant number of neonates who fail to achieve certain thresholds do not survive [4,12]. Other approaches include assessments based on prenatal diagnostics, birth weight, Apgar scores, and associated anomalies. Although these parameters are not specific predictors for CDH, they significantly influence morbidity and long-term survival outcomes [8,25]. In our hospital, we focus on achieving the operative treatment standards recommended by the CDH EURO Consortium, emphasizing preoperative stabilization of respiratory and cardiovascular systems, which has contributed to improved treatment outcomes for patients with CDH [24].

Assessing the potential size of the diaphragmatic defect is equally critical, as our study, along with others, confirms a correlation between defect size and survival rates. Patients with diaphragmatic agenesis exhibit higher mortality compared to those with small or moderate defects [2,5].

We classified the size of the diaphragmatic defect as «agenesis» or type D (according to the CDH Study Group classification) if the entire hemidiaphragm or a significant portion of it (over 90%) was absent, leaving only a narrow, short muscular rim, primarily in the costal cartilage region. This condition necessitated securing the patch to the ribs both anteriorly and posteriorly [11].

Mortality associated with CDH in cases of diaphragmatic agenesis (type D) is significantly higher compared to smaller defects. According to the data from the international CDH Study Group, the survival to discharge of patients with diaphragmatic agenesis was 54%, compared to 89% for those without agenesis ( $P < 0.001$ ). In our hospital, the mortality rate among patients with diaphragmatic agenesis was 60%, aligning with the reported international figures [18,19].

The diaphragmatic agenesis repair typically requires the use of a large patch to create a tension-free neodiaphragm and effectively reposition the abdominal contents into the abdominal cavity, considering the viscero-peritoneal disproportion. A critical aspect is the secure fixation of the patch to the ribs along its perimeter to ensure stability. Despite advancements in surgical techniques, a certain percentage of patients, particularly those with diaphragmatic agenesis, require reoperations. According to the literature, the recurrence rate in this group ranges from 30% to 80% [6,15,26,27]. In our study, three reoperations (30%) were performed in the subgroup of patients with diaphragmatic agenesis: one patient with left-sided CDH experienced two hernia recurrences (at 6 and 15 months after the initial surgery), and another patient with right-sided CDH developed intestinal obstruction due to malrotation.

We developed the thoracalization concept of the abdominal cavity for the surgical repair of large CDH defects, which offers significant pathophysiological advantages and is performed via a thoracotomy approach. This approach allows to increase abdominal cavity volume by utilizing the semi-empty pleural space, creating favorable conditions for the proper repositioning of organs herniated into the thoracic cavity. The formation of a dome-shaped neodiaphragm reduces the empty volume of the hemithorax, stabilizes the mediastinum, and lowers the risk of barotrauma to the hypoplastic lung. Additionally, the increased abdominal cavity volume helps prevent abdominal compartment syndrome, which is a critical factor in postoperative recovery [14,15].

Patients with hemidiaphragm agenesis exhibit high mortality rates and frequent surgical complications, including CDH recurrence, gastroesophageal reflux, ventral hernia formation, and intestinal obstruction. Long-term risks include repeated recurrences, pectus excavatum, and scoliosis, attributed

to the inability of synthetic patches to adapt to the child's growth, thereby exerting additional tension on the chest wall at fixation points [1,26,27]. These patients require prolonged follow-up and thorough evaluation of postoperative outcomes.

### Conclusions

1. Patients with diaphragmatic agenesis have higher mortality compared to those with small to moderate defects. The size of the diaphragmatic defect is an independent prognostic factor and may serve as a marker for the degree of pulmonary hypo-

plasia, pulmonary hypertension and viscerocranial disproportion.

2. The optimal surgical management of CDH with large defect or diaphragm agenesis involves diaphragm repair using an oversized synthetic patch to form a neo-dome of diaphragm based on the concept of thoracalization of the abdominal cavity.

3. Further efforts should focus on accurate determining of the defect size prior to surgery, ideally prenatally, to precisely assess the relationship between the diaphragmatic defect and actual lung hypoplasia.

*No conflict of interests was declared by the authors.*

### REFERENCES/ЛІТЕРАТУРА

- Aydin E, Lim FY, Kingma P, Haberman B, Rymeski B et al. (2019, Mar). Congenital diaphragmatic hernia: the good, the bad, and the tough. *Pediatr Surg Int.* 35(3): 303-313. Epub 2019 Jan 24. doi: 10.1007/s00383-019-04442-z. PMID: 30680439.
- Burgos CM, Frenckner B, Luco M, Harting MT, Lally PA, Lally KP et al. (2019, Apr). Prenatally versus postnatally diagnosed congenital diaphragmatic hernia - Side, stage, and outcome. *J Pediatr Surg.* 54(4): 651-655. Epub 2018 Apr 14. doi: 10.1016/j.jpedsurg.2018.04.008. PMID: 29753526.
- Burgos CM, Modée A, Öst E, Frenckner B. (2017, Apr). Addressing the causes of late mortality in infants with congenital diaphragmatic hernia. *J Pediatr Surg.* 52(4): 526-529. Epub 2016 Sep 5. doi: 10.1016/j.jpedsurg.2016.08.028. PMID: 27624564.
- Chatterjee D, Ing RJ, Gien J. (2020, Sep). Update on Congenital Diaphragmatic Hernia. *Anesth Analg.* 131(3): 808-821. doi: 10.1213/ANE.0000000000004324. PMID: 31335403
- Chock VY, Danzer E, Chung S, Noh CY, Ebanks AH, Harting MT et al. (2022, Jan). In-Hospital Morbidities for Neonates with Congenital Diaphragmatic Hernia: The Impact of Defect Size and Laterality. *J Pediatr.* 240: 94-101.e6. Epub 2021 Sep 7. doi: 10.1016/j.jpeds.2021.09.001. PMID: 34506854.
- Cioci AC, Urrechaga EM, Parreco J, Remer LF, Cowan M, Perez EA et al. (2021, Sep). One-year outcomes of congenital diaphragmatic hernia repair: Factors associated with recurrence and complications. *J Pediatr Surg.* 56(9): 1542-1546. Epub 2020 Oct 1. doi: 10.1016/j.jpedsurg.2020.09.018. PMID: 33268050.
- Cordier AG, Russo FM, Deprest J, Benachi A. (2020, Feb). Prenatal diagnosis, imaging, and prognosis in Congenital Diaphragmatic Hernia. *Semin Perinatol.* 44(1): 51163. Epub 2019 Jul 30. doi: 10.1053/j.semper.2019.07.002. PMID: 31439324.
- Coughlin MA, Werner NL, Gajarski R, Gadepalli S, Hirschl R, Barks J et al. (2016, Jul). Prenatally diagnosed severe CDH: mortality and morbidity remain high. *J Pediatr Surg.* 51(7): 1091-1095. Epub 2015 Nov 10. doi: 10.1016/j.jpedsurg.2015.10.082. PMID: 26655216.
- Deprest JA, Nicolaides KH, Benachi A, Gratacos E, Ryan G, Persico N et al. (2021, Jul 8). Randomized Trial of Fetal Surgery for Severe Left Diaphragmatic Hernia. *N Engl J Med.* 385(2): 107-118. Epub 2021 Jun 8. doi: 10.1056/NEJMoa2027030. PMID: 34106556; PMCID: PMC7613453.
- Gupta VS, Harting MT, Lally PA, Miller CC, Hirschl RB, Davis CF et al. (2023, Mar 1). Mortality in Congenital Diaphragmatic Hernia: A Multicenter Registry Study of Over 5000 Patients Over 25 Years. *Ann Surg.* 277(3): 520-527. Epub 2021 Jul 29. doi: 10.1097/SLA.0000000000005113. PMID: 34334632.
- Harting MT, Lally KP. (2014, Dec). The Congenital Diaphragmatic Hernia Study Group registry update. *Semin Fetal Neonatal Med.* 19(6): 370-375. Epub 2014 Oct 11. doi: 10.1016/j.siny.2014.09.004. PMID: 25306471.
- Kirby E, Keijzer R. (2020, Apr). Congenital diaphragmatic hernia: current management strategies from antenatal diagnosis to long-term follow-up. *Pediatr Surg Int.* 36(4): 415-429. Epub 2020 Feb 18. doi: 10.1007/s00383-020-04625-z. PMID: 32072236.
- Kokhanov A, Lau C, Garg M, Jen H, Chu A. (2022, Jul 8). ECMO utilization in infants with congenital diaphragmatic hernia in the USA. *World J Pediatr Surg.* 5(4): e000393. doi: 10.1136/wjps-2021-000393. PMID: 36474734; PMCID: PMC9717354.
- Kryvchenya DYU, Benzar IM, Rudenko Ye O, Shulzhyk II. (2015). Reoperations in children with CDH from the high-risk group. *Neonatology, khirurgiia ta perynatalna medytsyna.* 4(54): 75-81 [Кривченя ДЮ, Руденко ЄО, Шульжик ІІ. (2015). Порівняльна оцінка результатів хірургічного лікування новонароджених дітей з ВДГ через лапаротомний та торакотомний доступи. *Неонатологія, хірургія та перинатальна медицина.* 4(54): 75-81].
- Kryvchenya DYU, Rudenko EO, Shulzhyk II. (2022). The main risk factors for reoperations in children with congenital diaphragmatic hernias. *Paediatric Surgery (Ukraine).* 1(74): 20-26. [Кривченя ДЮ, Руденко ЄО, Шульжик ІІ. (2022). Основні чинники ризику повторних операцій у дітей з вродженими діафрагмальними грижами. *Хірургія дитячого віку (Україна).* 1(74): 20-26]. doi: 10.15574/PS.2022.74.20.
- Macchini F, Raffaeli G, Amodeo I, Ichino M, Encinas JL, Martinez L et al. (2022, Feb 9). Recurrence of Congenital Diaphragmatic Hernia: Risk Factors, Management, and Future Perspectives. *Front Pediatr.* 10: 823180. doi: 10.3389/fped.2022.823180. PMID: 35223699; PMCID: PMC8864119.
- Mishalany HG, Nakada K, Woolley MM. (1979). Congenital diaphragmatic hernias: eleven years' experience. *Arch Surg.* 114: 1118-1123.
- Morini F, Lally PA, Lally KP, Bagolan P. (2015, Dec). The Congenital Diaphragmatic Hernia Study Group Registry. *Eur J Pediatr Surg.* 25(6): 488-496. Epub 2015 Dec 7. doi: 10.1055/s-0035-1569151. PMID: 26642385.
- Morini F, Lally KP, Lally PA, Crisafulli RM, Capolupo I, Bagolan P. (2017, Sep 14). Treatment Strategies for Congenital Diaphragmatic Hernia: Change Sometimes Comes Bearing Gifts. *Front Pediatr.* 5: 195. doi: 10.3389/fped.2017.00195. PMID: 28959686; PMCID: PMC5603669.
- Paoletti M, Raffler G, Gaffi MS, Antounians L, Lauriti G, Zani A. (2020, Nov). Prevalence and risk factors for congenital diaphragmatic hernia: A global view. *J Pediatr Surg.* 55(11): 2297-2307. Epub 2020 Jun 20. doi: 10.1016/j.jpedsurg.2020.06.022. PMID: 32690291.
- Perrone EE, Deprest JA. (2021, May). Fetal endoscopic tracheal occlusion for congenital diaphragmatic hernia: a narrative review of the history, current practice, and future directions. *Transl Pediatr.* 10(5): 1448-1460. doi: 10.21037/tp-20-130. PMID: 34189104; PMCID: PMC8192998.
- Rafat N, Schaible T. (2019, Aug 8). Extracorporeal Membrane Oxygenation in Congenital Diaphragmatic Hernia. *Front Pediatr.*

- atr. 7: 336. doi: 10.3389/fped.2019.00336. PMID: 31440491; PMCID: PMC6694279.
23. Robertson JO, Criss CN, Hsieh LB, Matsuko N, Gish JS, Mon RA et al. (2018, Apr). Comparison of early versus delayed strategies for repair of congenital diaphragmatic hernia on extracorporeal membrane oxygenation. *J Pediatr Surg.* 53(4): 629-634. Epub 2017 Nov 22. doi: 10.1016/j.jpedsurg.2017.10.056. PMID: 29173775.
24. Snoek KG, Reiss IK, Greenough A, Capolupo I, Urlesberger B, Wesel L et al. (2016). Standardized Postnatal Management of Infants with Congenital Diaphragmatic Hernia in Europe: The CDH EURO Consortium Consensus - 2015 Update. *Neonatology.* 110(1): 66-74. Epub 2016 Apr 15. doi: 10.1159/000444210. PMID: 27077664.
25. Vieira R, Pearse R, Rankin J. (2018, Oct 2). Mortality factors in infants with congenital diaphragmatic hernia: A systematic review. *Birth Defects Res.* 110(16): 1241-1249. Epub 2018 Sep 10. doi: 10.1002/bdr2.1376. PMID: 30198646.
26. Yamoto M, Nagata K, Terui K, Hayakawa M, Okuyama H, Amari S et al. (2022, Jun 8). Long-Term Outcomes of Congenital Diaphragmatic Hernia: Report of a Multicenter Study in Japan. *Children (Basel).* 9(6): 856. doi: 10.3390/children9060856. PMID: 35740795; PMCID: PMC9222080.
27. Yokota K, Uchida H, Kaneko K, Ono Y, Murase N et al. (2014, Sep). Surgical complications, especially gastroesophageal reflux disease, intestinal adhesion obstruction, and diaphragmatic hernia recurrence, are major sequelae in survivors of congenital diaphragmatic hernia. *Pediatr Surg Int.* 30(9): 895-899. Epub 2014 Aug 9. doi: 10.1007/s00383-014-3575-x. PMID: 25106890.
28. Yu PT, Jen HC, Rice-Townsend S, Guner YS. (2020, Feb). The role of ECMO in the management of congenital diaphragmatic hernia. *Semin Perinatol.* 44(1): 151166. Epub 2019 Jul 30. doi: 10.1053/j.semperi.2019.07.005. PMID: 31472951.
- 

**Відомості про авторів:**

**Руденко Євген Олегович** – д.мед.н., проф. каф. дитячої хірургії НМУ ім. О.О. Богомольця. Адреса: м. Київ, вул. В. Чорновола, 28/1. <https://orcid.org/0000-0002-7532-1517>.

**Кривченя Данило Юліанович** – д.мед.н., проф., проф. каф. дитячої хірургії НМУ ім. О.О. Богомольця. Адреса: м. Київ, вул. В. Чорновола, 28/1. <https://orcid.org/0000-0001-6008-9658>.

**Шульжик Ігор Іванович** – лікар-хірург дитячий відділення хірургії новонароджених та недоношених дітей НДСЛ «ОХМАТДИТ». Адреса: м. Київ, вул. В. Чорновола, 28/1. <https://orcid.org/0000-0002-5676-2421>.

Стаття надійшла до редакції 21.08.2024 р., прийнята до друку 12.11.2024 р.