

**E.R.M. Jauniaux, Z. Alfrevic, A.G. Bhide, M.A. Belfort, G.J. Burton,  
S.L. Collins, S. Dornan, D. Jurkovic, G. Kayem, J. Kingdom, R. Silver, L. Sentilhes**

## **Placenta Praevia and Placenta Accreta: Diagnosis and Management**

**Royal College of Obstetricians and Gynaecologists (RCOG)**

Green-top Guideline No. 27a

September 2018

BJOG 2018 No. 126: e1-e48

doi: 10.1111/1471-0528.15306

This is the fourth edition of this guideline. The first, published in 2001, was entitled Placenta Praevia: Diagnosis and Management; the second, published in 2005, was entitled Placenta Praevia and Placenta Praevia Accreta: Diagnosis and Management; and the third, published in 2011, was entitled Placenta Praevia, Placenta Praevia Accreta and Vasa Praevia: Diagnosis and Management.

The management and diagnosis of vasa praevia is addressed in Green-top Guideline No. 27b.

### **Executive summary**

#### **Antenatal diagnosis and care of women with placenta praevia or a low-lying placenta**

<i>What are the risk factors for women with placenta praevia or a low-lying placenta?</i>	
Caesarean delivery is associated with an increased risk of placenta praevia in subsequent pregnancies. This risk rises as the number of prior caesarean sections increases. [New 2018]	B
Assisted reproductive technology and maternal smoking increase the risk of placenta praevia. [New 2018]	B
<i>Should we screen women for placenta praevia or a low-lying placenta, if so, at what gestation and with what follow-up?</i>	
The midpregnancy routine fetal anomaly scan should include placental localisation thereby identifying women at risk of persisting placenta praevia or a low-lying placenta. [New 2018]	✓
The term placenta praevia should be used when the placenta lies directly over the internal os. For pregnancies at more than 16 weeks of gestation the term low-lying placenta should be used when the placental edge is less than 20 mm from the internal os on transabdominal or transvaginal scanning (TVS). [New 2018]	D
If the placenta is thought to be low lying (less than 20 mm from the internal os) or praevia (covering the os) at the routine fetal anomaly scan, a follow-up ultrasound examination including a TVS is recommended at 32 weeks of gestation to diagnose persistent low-lying placenta and/or placenta praevia.	D
<i>What is the role and what are the risks of TVS?</i>	
Clinicians should be aware that TVS for the diagnosis of placenta praevia or a low-lying placenta is superior to transabdominal and transperineal approaches, and is safe. [New 2018]	✓
In women with a persistent low-lying placenta or placenta praevia at 32 weeks of gestation who remain asymptomatic, an additional TVS is recommended at around 36 weeks of gestation to inform discussion about mode of delivery. [New 2018]	D
Cervical length measurement may help facilitate management decisions in asymptomatic women with placenta praevia. A short cervical length on TVS before 34 weeks of gestation increases the risk of preterm emergency delivery and massive haemorrhage at caesarean section. [New 2018]	D
<i>Where should women with a low-lying placenta or placenta praevia be cared for in the third trimester?</i>	
<i>Women with recurrent bleeding (low-lying placenta or placenta praevia)</i>	
Tailor antenatal care, including hospitalisation, to individual woman's needs and social circumstances, e.g. distance between home and hospital and availability of transportation, previous bleeding episodes, haematology laboratory results, and acceptance of receiving donor blood or blood products. [New 2018]	✓
Where hospital admission has been decided, an assessment of risk factors for venous thromboembolism in pregnancy should be performed as outlined in the Royal College of Obstetricians and Gynaecologists Green-top Guideline No. 37a. This will need to balance the risk of developing a venous thromboembolism against the risk of bleeding from a placenta praevia or low lying placenta.	D
It should be made clear to any woman being treated at home in the third trimester that she should attend the hospital immediately if she experiences any bleeding, including spotting, contractions or pain (including vague suprapubic period-like aches).	✓
Asymptomatic women (low-lying placenta or placenta praevia) Women with asymptomatic placenta praevia or a low-lying placenta in the third trimester should be counselled about the risks of preterm delivery and obstetric haemorrhage, and their care should be tailored to their individual needs.	✓
Women with asymptomatic placenta praevia confirmed at the 32-week follow-up scan and managed at home should be encouraged to ensure they have safety precautions in place, including having someone available to help them as necessary and ready access to the hospital.	✓

<i>Is there a place for cervical cerclage in women with placenta praevia or a low-lying placenta?</i>	
The use of cervical cerclage to reduce bleeding and prolong pregnancy is not supported by sufficient evidence to recommend its use outside of a clinical trial.	✓
<i>In what circumstances, and at what gestation, should women be offered antenatal corticosteroids?</i>	
A single course of antenatal corticosteroid therapy is recommended between 34 <sup>+0</sup> and 35 <sup>+6</sup> weeks of gestation for pregnant women with a low-lying placenta or placenta praevia and is appropriate prior to 34 <sup>+0</sup> weeks of gestation in women at higher risk of preterm birth. [New 2018]	✓
<i>Is there a place for the use of tocolytics in women presenting with symptomatic low-lying placenta or placenta praevia, who are in suspected preterm labour?</i>	
Tocolysis for women presenting with symptomatic placenta praevia or a low-lying placenta may be considered for 48 hours to facilitate administration of antenatal corticosteroids. [New 2018]	C
If delivery is indicated based on maternal or fetal concerns, tocolysis should not be used in an attempt to prolong gestation. [New 2018]	C
<i>At what gestation should planned delivery occur?</i>	
Late preterm (34 <sup>+0</sup> to 36 <sup>+6</sup> weeks of gestation) delivery should be considered for women presenting with placenta praevia or a low-lying placenta and a history of vaginal bleeding or other associated risk factors for preterm delivery. [New 2018]	C
Delivery timing should be tailored according to antenatal symptoms and, for women presenting with uncomplicated placenta praevia, delivery should be considered between 36 <sup>+0</sup> and 37 <sup>+0</sup> weeks of gestation. [New 2018]	C
<i>In what situations is vaginal delivery appropriate for women with a low-lying placenta?</i>	
In women with a third trimester asymptomatic low-lying placenta the mode of delivery should be based on the clinical background, the woman's preferences, and supplemented by ultrasound findings, including the distance between the placental edge and the fetal head position relative to the leading edge of the placenta on TVS. [New 2018]	D

### Optimising the delivery of women with placenta praevia

Prior to delivery, all women with placenta praevia and their partners should have a discussion regarding delivery. Indications for blood transfusion and hysterectomy should be reviewed and any plans to decline blood or blood products should be discussed openly and documented.	✓
Placenta praevia and anterior low-lying placenta carry a higher risk of massive obstetric haemorrhage and hysterectomy. Delivery should be arranged in a maternity unit with on-site blood transfusion services and access to critical care.	D
Women with atypical antibodies form a particularly high-risk group and the care of these women should involve discussions with the local haematologist and blood bank.	D
Prevention and treatment of anaemia during the antenatal period is recommended for women with placenta praevia or a low-lying placenta as for any pregnant woman.	D

### Delivery for women with placenta praevia or a low-lying placenta

<i>What grade of obstetrician and anaesthetist should attend the caesarean delivery of a woman with placenta praevia?</i>	
As a minimum requirement for a planned caesarean section for a woman with placenta praevia, the surgical procedure should be carried out by an appropriately experienced operator. [New 2018]	✓
In cases of planned caesarean section for placenta praevia or a low-lying placenta, a senior obstetrician (usually a consultant) and senior anaesthetist (usually a consultant) should be present within the delivery or theatre suite where the surgery is occurring.	✓
When an emergency arises, the senior obstetrician and senior anaesthetist should be alerted immediately and attend urgently.	✓
<i>What anaesthetic procedure is most appropriate for women having a caesarean section for placenta praevia?</i>	
Regional anaesthesia is considered safe and is associated with lower risks of haemorrhage than general anaesthesia for caesarean delivery in women with placenta praevia or a low-lying placenta. Women with anterior placenta praevia or a low-lying placenta should be advised that it may be necessary to convert to general anaesthesia if required and asked to consent. [New 2018]	D
<i>What blood products should be available?</i>	
Close liaison with the hospital transfusion laboratory is essential for women presenting with placenta praevia or a low-lying placenta. [New 2018]	✓
Rapid infusion and fluid warming devices should be immediately available. [New 2018]	✓
Cell salvage is recommended for women where the anticipated blood loss is great enough to induce anaemia, in particular, in women who would decline blood products.	D
<i>What surgical approach should be used for women with placenta praevia or a low-lying placenta?</i>	
Consider vertical skin and/or uterine incisions when the fetus is in a transverse lie to avoid the placenta, particularly below 28 weeks of gestation. [New 2018]	✓
Consider using preoperative and/or intraoperative ultrasonography to precisely determine placental location and the optimal place for uterine incision. [New 2018]	D
If the placenta is transected during the uterine incision, immediately clamp the umbilical cord after fetal delivery to avoid excessive fetal blood loss. [New 2018]	D
If pharmacological measures fail to control haemorrhage, initiate intrauterine tamponade and/or surgical haemostatic techniques sooner rather than later. Interventional radiological techniques should also be urgently employed where possible. [New 2018]	C
Early recourse to hysterectomy is recommended if conservative medical and surgical interventions prove ineffective. [New 2018]	D

**Antenatal diagnosis and outcome of women with placenta accreta spectrum**

<i>What are the risk factors for women with placenta accreta spectrum?</i>	
The major risk factors for placenta accreta spectrum are history of accreta in a previous pregnancy, previous caesarean delivery and other uterine surgery, including repeated endometrial curettage. This risk rises as the number of prior caesarean sections increases. [New 2018]	B
Women requesting elective caesarean delivery for non-medical indications should be informed of the risk of placenta accreta spectrum and its consequences for subsequent pregnancies. [New 2018]	✓
<i>How can placenta accreta spectrum be suspected and diagnosed antenatally?</i>	
Antenatal diagnosis of placenta accreta spectrum is crucial in planning its management and has been shown to reduce maternal morbidity and mortality. [New 2018]	D
Previous caesarean delivery and the presence of an anterior low-lying placenta or placenta praevia should alert the antenatal care team of the higher risk of placenta accreta spectrum.	D
<i>Ultrasound screening and diagnosis of placenta accreta spectrum</i>	
Ultrasound imaging is highly accurate when performed by a skilled operator with experience in diagnosing placenta accreta spectrum. [New 2018]	C
Refer women with any ultrasound features suggestive of placenta accreta spectrum to a specialist unit with imaging expertise. [New 2018]	B
Women with a history of previous caesarean section seen to have an anterior low-lying placenta or placenta praevia at the routine fetal anomaly scan should be specifically screened for placenta accreta spectrum. [New 2018]	D
<i>Is there a role for magnetic resonance imaging (MRI) in the diagnosis of placenta accreta spectrum?</i>	
Clinicians should be aware that the diagnostic value of MRI and ultrasound imaging in detecting placenta accreta spectrum is similar when performed by experts. [New 2018]	C
MRI may be used to complement ultrasound imaging to assess the depth of invasion and lateral extension of myometrial invasion, especially with posterior placentation and/or in women with ultrasound signs suggesting parametrial invasion.	✓
<i>Where should women with placenta accreta spectrum be cared for?</i>	
Women diagnosed with placenta accreta spectrum should be cared for by a multidisciplinary team in a specialist centre with expertise in diagnosing and managing invasive placentation. [New 2018]	✓
Delivery for women diagnosed with placenta accreta spectrum should take place in a specialist centre with logistic support for immediate access to blood products, adult intensive care unit and neonatal intensive care unit by a multidisciplinary team with expertise in complex pelvic surgery. [New 2018]	D
<i>When should delivery be planned for women with placenta accreta spectrum?</i>	
In the absence of risk factors for preterm delivery in women with placenta accreta spectrum, planned delivery at 35 <sup>+0</sup> to 36 <sup>+6</sup> weeks of gestation provides the best balance between fetal maturity and the risk of unscheduled delivery. [New 2018]	✓

**Planning delivery of women with suspected placenta accreta spectrum**

Once the diagnosis of placenta accreta spectrum is made, a contingency plan for emergency delivery should be developed in partnership with the woman, including the use of an institutional protocol for the management of maternal haemorrhage. [New 2018]	✓
<i>What should be included in the consent form for caesarean section in women with suspected placenta accrete spectrum?</i>	
Any woman giving consent for caesarean section should understand the risks associated with caesarean section in general, and the specific risks of placenta accreta spectrum in terms of massive obstetric haemorrhage, increased risk of lower urinary tract damage, the need for blood transfusion and the risk of hysterectomy.	✓
Additional possible interventions in the case of massive haemorrhage should also be discussed, including cell salvage and interventional radiology where available. [New 2018]	D
<i>What healthcare professionals should be involved?</i>	
The elective delivery of women with placenta accreta spectrum should be managed by a multidisciplinary team, which should include senior anaesthetists, obstetricians and gynaecologists with appropriate experience in managing the condition and other surgical specialties if indicated. In an emergency, the most senior clinicians available should be involved.	✓
<i>What anaesthetic is most appropriate for delivery?</i>	
The choice of anaesthetic technique for caesarean section for women with placenta accrete spectrum should be made by the anaesthetist conducting the procedure in consultation with the woman prior to surgery.	✓
The woman should be informed that the surgical procedure can be performed safely with regional anaesthesia but should be advised that it may be necessary to convert to general anaesthesia if required and asked to consent to this. [New 2018]	D

## Optimising the delivery of women with placenta accreta spectrum

<i>What surgical approach should be used for women with placenta accreta spectrum?</i>	
Caesarean section hysterectomy with the placenta left in situ is preferable to attempting to separate it from the uterine wall.	C
When the extent of the placenta accreta is limited in depth and surface area, and the entire placental implantation area is accessible and visualised (i.e. completely anterior, fundal or posterior without deep pelvic invasion), uterus preserving surgery may be appropriate, including partial myometrial resection. [New 2018]	✓
Uterus preserving surgical techniques should only be attempted by surgeons working in teams with appropriate expertise to manage such cases and after appropriate counselling regarding risks and with informed consent. [New 2018]	D
There are currently insufficient data to recommend the routine use of ureteric stents in placenta accreta spectrum. The use of stents may have a role when the urinary bladder is invaded by placental tissue (see section 8.4.2). [New 2018]	C
<i>What surgical approach should be used for women with placenta percreta?</i>	
There is limited evidence to support uterus preserving surgery in placenta percreta and women should be informed of the high risk of peripartum and secondary complications, including the need for secondary hysterectomy. [New 2018]	D
<i>Expectant management (leaving the placenta in situ)</i>	
Elective peripartum hysterectomy may be unacceptable to women desiring uterine preservation or considered inappropriate by the surgical team. In such cases, leaving the placenta in situ should be considered. [New 2018]	D
When the placenta is left in situ, local arrangements need to be made to ensure regular review, ultrasound examination and access to emergency care should the woman experience complications, such as bleeding or infection. [New 2018]	D
Methotrexate adjuvant therapy should not be used for expectant management as it is of unproven benefit and has significant adverse effects. [New 2018]	C
<i>When is interventional radiology indicated?</i>	
Larger studies are necessary to determine the safety and efficacy of interventional radiology before this technique can be advised in the routine management of placenta accreta spectrum. [New 2018]	D
Women diagnosed with placenta accreta spectrum who decline donor blood transfusion should be cared for in a unit with an interventional radiology service.	D
<i>How are women with undiagnosed or unsuspected placenta accreta spectrum best managed at delivery?</i>	
If at the time of an elective repeat caesarean section, where both mother and baby are stable, it is immediately apparent that placenta percreta is present on opening the abdomen, the caesarean section should be delayed until the appropriate staff and resources have been assembled and adequate blood products are available. This may involve closure of the maternal abdomen and urgent transfer to a specialist unit for delivery. [New 2018]	✓
In case of unsuspected placenta accreta spectrum diagnosed after the birth of the baby, the placenta should be left in situ and an emergency hysterectomy performed. [New 2018]	D

### 1. Purpose and scope

The purpose of this guideline is to describe the diagnostic modalities and review the evidence-based approach to the clinical management of pregnancies complicated by placenta praevia and placenta accreta.

### 2. Introduction and background epidemiology

Placenta praevia and placenta accreta are associated with high maternal and neonatal morbidity and mortality [1–5]. The rates of placenta praevia and accreta have increased and will continue to do so as a result of rising rates of caesarean deliveries, increased maternal age and use of assisted reproductive technology (ART), placing greater demands on maternity-related resources. The highest rates of complication for both mother and newborn are observed when these conditions are only diagnosed at delivery.

#### 2.1. Placenta praevia

Determining placental location is one of the first aims of routine midpregnancy (18<sup>+6</sup> to 21<sup>+6</sup> weeks of gestation) transabdominal obstetric ultrasound examination [6,7]. Placenta praevia was originally defined using transabdominal scan (TAS) as a placenta developing within the lower uterine segment and graded according to the relationship and/or the distance between the lower placental edge and the internal os of the uterine cervix. Grade I or minor praevia is defined as a lower edge inside the lower uterine segment; grade II or marginal praevia as a lower edge reaching the internal os; grade III or partial praevia when the placenta partially covers the cervix; and grade IV or complete praevia when the placenta completely covers the cervix. Grades I and II are also often defined as ‘minor’ placenta praevia whereas grades III and IV are referred to as ‘major’ placenta praevia.

The introduction of transvaginal scanning (TVS) in obstetrics in the 1980s has allowed for a more precise evaluation of the distance between the placental edge and the internal os. A recent multidisciplinary workshop of the American Institute of Ultrasound in Medicine (AIUM) [8] has recommended discontinuing the use of the terms 'partial' and 'marginal', suggesting that the term 'placenta praevia' is used when the placenta lies directly over the internal os. For pregnancies greater than 16 weeks of gestation, the placenta should be reported as 'low lying' when the placental edge is less than 20 mm from the internal os, and as normal when the placental edge is 20 mm or more from the internal os on TAS or TVS. This new classification could better define the risks of perinatal complications, such as antepartum haemorrhage and major postpartum haemorrhage (PPH) [9,10], and has the potential of improving the obstetric management of placenta praevia. Recent articles reviewed in this guideline refer to the AIUM classification.

The estimated incidence of placenta praevia at term is 1 in 200 pregnancies [5,9]. However, this is dependent on the definition used and is likely to change with the introduction of the AIUM classification described above and with the rising incidence of the main risk factors, i.e. prior caesarean delivery and pregnancies resulting from ART. The relationship between a low-lying placenta or placenta praevia and a velamentous insertion of the umbilical cord is presented and discussed in the sister Green-top Guideline No. 27b: Vasa Praevia: Diagnosis and Management.

## 2.2. Placenta accrete

Placenta accreta is a histopathological term first defined by Irving and Hertig in 1937, as the «abnormal adherence of the afterbirth in whole or in parts to the underlying uterine wall in the partial or complete absence of decidua» [11]. Irving and Hertig did not include abnormally invasive placentation in their series and thus, their description was limited to abnormally adherent placenta. Depending on the depth of villous tissue invasiveness, placenta accreta was subsequently subdivided by modern pathologists into 'creta' or 'adherenta' where the villi adheres superficially to the myometrium without interposing decidua; 'increta' where the villi penetrate deeply into the uterine myometrium down to the serosa; and 'percreta' where the villous tissue perforates through the entire uterine wall and may invade the surrounding pelvic organs, such as the bladder [12–14]. Cases of placenta accreta are also often subdivided into total, partial or focal according to the amount of placental tissue involved and the different depths of accreta placentation have been found to co-exist in the same case [12,15]. Thus, placenta accreta is a spectrum disorder ranging from abnormally adherent to deeply invasive placental tissue.

Detailed data on clinical findings and, where possible, on histopathological examination are essential when describing different diagnostic or management techniques [16,17]. The diagnostic conundrum is obvious at the abnormally adherent end of the spectrum where the differential diagnosis between a difficult manual removal and an abnormally adherent or placenta accreta may be impossible in the absence of histopathological confirmation. These diagnostic difficulties probably explain the current wide variation in reported prevalence of placenta accreta ranging between 1 in 300 and 1 in 2000 pregnancies [1–5], and highlight the need for a standardised approach to imaging, clinical and histopathological descriptions. In the last decade, even the condition itself has begun to be known by many different names, with 'morbidly adherent placenta' becoming particularly popular. This terminology was originally used in the 19th century to describe the clinical complications associated with a retained placenta. This terminology is misleading as 'morbidly adherent' does not encompass the abnormally invasive end of the accreta spectrum (increta and percreta), which usually have the worst clinical outcomes [16,17]. In order to overcome these difficulties, the terms 'placenta accrete spectrum' or 'abnormally adherent and invasive placenta' should be used to include both the abnormally adherent and invasive forms of accreta placentation [18]. In this guideline, the term placenta accreta spectrum will be used.

In the 1990s, the maternal mortality of placenta percreta was reported to be as high as 7% of cases [19]. More recent large series have reported lower rates of maternal death and this is likely to be further improved by screening for placenta accreta spectrum in women at high risk and in planning the delivery in specialist centres [20–22].



### 3. Identification and assessment of evidence

This guideline was developed in accordance with standard methodology for producing Royal College of Obstetricians and Gynaecologists (RCOG) Green-top Guidelines. The Cochrane Library (including the Cochrane Database of Systematic Reviews and the Database of Abstracts of Reviews of Effects [DARE]), EMBASE, Trip, MEDLINE and PubMed (electronic databases) were searched for relevant randomised controlled trials (RCT), systematic reviews and meta-analyses. The search was restricted to articles published between May 2009 and July 2016 (the search for the previous guideline was up to May 2009). A top-up literature search was performed in March 2018. The databases were searched using the relevant Medical Subject Headings (MeSH) terms, including all subheadings, and this was combined with a keyword search. Search words included 'placenta praevia', 'low lying placenta', 'placenta accreta', 'placenta increta', 'placenta percreta', 'abnormally adherent placenta' and 'abnormally invasive placenta'. The search was restricted to humans and the English language. The National Library for Health and the National Guideline Clearinghouse were also searched for relevant guidelines and reviews.

Where possible, recommendations are based on available evidence. In the absence of published evidence, these have been annotated as 'good practice points'. Further information about the assessment of evidence and the grading of recommendations may be found in Appendix 1.

### 4. Antenatal diagnosis and care of women with placenta praevia or a low-lying placenta

#### 4.1. What are the risk factors for women with placenta praevia or a low-lying placenta?

Caesarean delivery is associated with an increased risk of placenta praevia in subsequent pregnancies. This risk rises as the number of prior caesarean sections increases. [New 2018]	B
ART and maternal smoking increase the risk of placenta praevia. [New 2018]	B
In 1997, a meta-analysis of the association of placenta praevia with history of caesarean delivery found a dose-response pattern for the relative risk (RR) of placenta praevia of 4.5 (95% CI 3.6–5.5) for one, 7.4 (95% CI 7.1–7.7) for two, 6.5 (95% CI 3.6–11.6) for three, and 44.9 (95% CI 13.5–149.5) for four or more prior caesarean deliveries compared with vaginal delivery [23].	Evidence level 2++
A systematic review and meta-analysis of 22 studies including over 2 million deliveries indicated that the incidence of placenta praevia increases from 10 in 1000 deliveries with one previous caesarean delivery to 28 in 1000 with three or more caesarean deliveries [24]. A 2014 meta-analysis confirmed these findings and reported an overall odds ratio (OR) of 1.47 (95% CI 1.44–1.51) for placenta praevia after caesarean section [25].	Evidence level 1+
Cohort studies have also reported that a second pregnancy within 1 year of a caesarean section is associated with an increased risk of placenta praevia (RR 1.7, 95% CI 0.9–3.1). <sup>26</sup> Compared with vaginal birth, a previous prelabour caesarean section is associated with an increased risk of placenta praevia in the second delivery (adjusted OR [aOR] 2.62, 95% CI 1.24–5.56) [27].	Evidence level 2++
There have been contradictory reports regarding the incidence of placenta praevia in multiple pregnancies. A retrospective cohort study of 1 172 405 twin live births and stillbirths in the USA between 1989 and 1998 found no increased risk in twins [28]. A retrospective cohort of 67 895 singleton and twin pregnancies found that dichorionic (aOR 1.54, 95% CI 1.15–2.06) and monochorionic (RR 3.29, 95% CI 1.32–8.21) twin pregnancies have an increased risk of placenta praevia compared with singletons [29].	Evidence level 2+
ART is associated with a higher incidence of placenta praevia independent of the high rate of multiple pregnancies generated by the technique used [30,31]. A 2016 meta-analysis of ART singleton pregnancies reported a RR of 3.71 (95% CI 2.67–5.16) for placenta praevia [32] that was confirmed by a 2017 metaanalysis (OR 2.67, 95% CI 2.01–3.34) [33]. Furthermore, a 2017 meta-analysis of the impact of maternal smoking on placental position [34] (OR 1.42, 95% CI 1.30–1.50) has found an increased risk of placenta praevia.	Evidence level 1+
Advanced maternal age has been also associated with a slight increase in the risk of placenta praevia (OR 1.08, 95% CI 1.07–1.09) but this effect may be due to parity [35].	Evidence level 2-

#### 4.2. Should we screen women for placenta praevia or a low-lying placenta, if so, at what gestation and with what follow-up?

The midpregnancy routine fetal anomaly scan should include placental localisation thereby identifying women at risk of persisting placenta praevia or a low-lying placenta. [New 2018]	✓
The term placenta praevia should be used when the placenta lies directly over the internal os. For pregnancies at more than 16 weeks of gestation the term low-lying placenta should be used when the placental edge is less than 20 mm from the internal os on TAS or TVS. [New 2018]	D
If the placenta is thought to be low lying (less than 20 mm from the internal os) or praevia (covering the os) at the routine fetal anomaly scan, a follow-up ultrasound examination including a TVS is recommended at 32 weeks of gestation to diagnose persistent low-lying placenta and/or placenta praevia.	D

Placenta praevia is a well-established complication of pregnancy associated with high maternal and perinatal complication rates [4–9]. The UK National Screening Committee (UK NSC) does not recommend a national screening program for placenta praevia, but it has supported current local practices of identifying it at the routine midpregnancy (18 <sup>+6</sup> to 21 <sup>+6</sup> weeks of gestation) antenatal screening ultrasound examination in women whose placenta extends onto the internal cervical os (www.screening.nhs.uk/policies) [36]. An update published in 2014 that included a literature search covering the period between January 2008 and November 2012 concluded that this practice is not supported by new evidence, but that the placental site is routinely reported at the time of the routine fetal anomaly scan. In turn, this routine study has become the main screening test for placenta praevia [37]. Apparent placental 'migration' following the development of the lower uterine segment during the third trimester of pregnancy results in the resolution of the low-lying placenta in 90% of the cases before term [38–46]. This is less likely to occur in women with a previous caesarean delivery [39].	Evidence level 4
In twin pregnancies, the likelihood of persistence of placenta praevia is also dependent on the gestational age at sonographic detection. Among those with placenta praevia diagnosed in the second trimester the majority of cases resolve by 32 weeks of gestation [29,47]. After 32 weeks of gestation around 50% of the remaining placenta praevia will resolve, with no further changes after 36 weeks of gestation [29].	Evidence level 2++
The timing of a confirmatory ultrasound examination in the third trimester has varied between 32 and 36 weeks of gestation depending on the extent of the placenta praevia over the internal cervical os. It is based on the perceived risk of antenatal haemorrhage, but there is no strong evidence that it makes a difference in the care of asymptomatic women [37]. The timing of the follow-up ultrasound examination should also be tailored according to a previous history of caesarean delivery to exclude an associated placenta accreta spectrum.	Evidence level 4

### 4.3. What is the role and what are the risks of TVS?

Clinicians should be aware that TVS for the diagnosis of placenta praevia or a low-lying placenta is superior to transabdominal and transperineal approaches, and is safe. [New 2018]	✓
In women with a persistent low-lying placenta or placenta praevia at 32 weeks of gestation who remain asymptomatic, an additional TVS is recommended at around 36 weeks of gestation to inform discussion about mode of delivery. [New 2018]	D
Cervical length measurement may help facilitate management decisions in asymptomatic women with placenta praevia. A short cervical length on TVS before 34 weeks of gestation increases the risk of preterm emergency delivery and massive haemorrhage at caesarean section. [New 2018]	D

TVS improves the accuracy of placental localisation particularly when the placenta is posterior or if the TAS is unclear, for example, due to maternal obesity or the presence of large uterine fibroids [5].	Evidence level 4
There is only one small (n=38) RCT comparing TAS and TVS for placenta praevia, which supports this safety profile and reports superior views, especially for posterior placentas [48].	Evidence level 1+
<p>If the distance between the internal os and the placental edge is 20 mm or more on TVS, the placental location should be recorded as normal and managed as per routine. Studies have not demonstrated an increased risk for caesarean section due to haemorrhage in these cases [4,5]. By contrast, if the placenta extends beyond the internal os on TVS during the second trimester, it is likely to be confirmed as placenta praevia at 32 weeks of gestation [48–50]. However, 'migration' is still possible after 32 weeks of gestation [50,51].</p> <p>TVS will reclassify 26–60% of placentas diagnosed as low lying at the routine fetal anomaly scan [52–54]. Overall, TVS has a high accuracy (positive predictive value of 93.3%, negative predictive value of 97.6% and false-negative rate of 2.33%) in predicting placenta praevia in women suspected of having a low-lying placenta on TAS in the second and early third trimester, with a sensitivity of 87.5% and a specificity of 98.8% [55].</p> <p>TVS has also been used to measure the cervical length to predict preterm birth [56] and cohort studies with low risks of confounding bias have shown that cervical length is a predictor of antepartum bleeding and emergency preterm caesarean section in placenta praevia [57–60]. A prospective cohort study of 59 women presenting with placenta praevia covering the internal os has shown that the best cut-off point for the identification of women at risk of haemorrhage requiring a caesarean delivery before 34 weeks of gestation is a cervical length of 31 mm or less (sensitivity of 83.3% and specificity of 76.6%). Women with a cervical length of less than 31 mm have a 16 times (OR 16.4, 95% CI 3.4–75.9) higher risk of emergency caesarean section due to massive haemorrhage [57]. Similarly, a prospective cohort study of 54 women with placenta praevia covering the internal os has shown that combining a cervical length of less than 30 mm and measurement of the lower placental edge thickness of more than 10 mm has a sensitivity of 83.3% and a specificity of 78.4% [58]. More prospective studies using a standardised ultrasound definition of placental edge thickness are required before this sign can be used in clinical practice.</p> <p>Compared with women with a long cervical length, women with a short cervical length (less than 25 mm) have a RR of 7.2 (95% CI 2.3–22.3) for massive haemorrhage during caesarean section for placenta praevia [59].</p>	Evidence level 2+
Serial TVS cervical length measurements from 26 weeks of gestation have indicated that when the length of the cervix decreases rapidly to 35 mm or less there is an increased risk of preterm caesarean section due to massive haemorrhage [60].	Evidence level 2-

#### 4.4. Where should women with a low-lying placenta or placenta praevia be cared for in the third trimester?

4.4.1. Women with recurrent bleeding (low-lying placenta or placenta praevia)	
Tailor antenatal care, including hospitalisation, to individual woman's needs and social circumstances, e.g. distance between home and hospital and availability of transportation, previous bleeding episodes, haematology laboratory results, and acceptance of receiving donor blood or blood products. [New 2018]	✓
Where hospital admission has been decided, an assessment of risk factors for venous thromboembolism in pregnancy should be performed as outlined in RCOG Green-top Guideline No. 37a. This will need to balance the risk of developing a venous thromboembolism against the risk of bleeding from a placenta praevia or low lying placenta.	D
It should be made clear to any woman being treated at home in the third trimester that she should attend the hospital immediately if she experiences any bleeding, including spotting, contractions or pain (including vague suprapubic period-like aches).	✓

The Cochrane systematic review by Nielson on the impact of an intervention in women diagnosed as having, or being likely to have a placenta praevia, which has not been updated since October 2002, includes only one small RCT (n=53) comparing hospital versus home care for symptomatic placenta praevia [61]. This trial found little evidence of any clear advantage or disadvantage to a policy of home versus hospital care, and the only significant difference was a reduction in length of hospital stay [62].	Evidence level 1-
Two large retrospective studies of women presenting with placenta praevia at the routine fetal anomaly scan have proposed scores to predict the risk of emergency caesarean section. The first study (n=250) found that the risk is increased if the first (sentinel) vaginal bleeding episode occurs before 29 weeks of gestation (OR 2.64, 95% CI 1.17–5.98), and with the occurrence of three or more episodes of antepartum haemorrhage (OR 2.53, 95% CI 1.1–5.86) [63]. The second (n=214) found that independent predictors for emergency delivery are a history of caesarean section (OR 4.7, 95% CI 1.2–12); antepartum haemorrhage on one (OR 7.5, 95% CI 2.5–23), two (OR 14, 95% CI 4.3–47), and three or more occasions (OR 27, 95% CI 8.3–90); and need for antenatal blood transfusion (OR 6.4, 95% CI 1.7–23) [10]. A retrospective study of 214 women with singleton pregnancies found that the risk of preterm emergency caesarean delivery increases with the number of antepartum bleeding episodes with one (OR 7.5, 95% CI 2.5–23), two (OR 14, 95% CI 4.3–47), and three or more (OR 27, 95% CI 8.3–90), as well as need for blood transfusion (OR 6.4, 95% CI 1.7–23). The results of these studies suggest that predictors for emergency delivery in women with placenta praevia can be used for individualised antenatal care regarding need for hospital admission, corticosteroid administration and timing of delivery.	Evidence level 2-
Admission to hospital during pregnancy is a risk factor for venous thromboembolism. RCOG Green-top Guideline No. 37a addresses thromboprophylaxis during pregnancy, including women at increased risk of haemorrhage.	Evidence level 4

4.4.2. Asymptomatic women (low-lying placenta or placenta praevia)	
Women with asymptomatic placenta praevia or a low-lying placenta in the third trimester should be counselled about the risks of preterm delivery and obstetric haemorrhage, and their care should be tailored to their individual needs.	✓
Women with asymptomatic placenta praevia confirmed at the 32-week follow-up scan and managed at home should be encouraged to ensure they have safety precautions in place, including having someone available to help them as necessary and ready access to the hospital.	✓
Most women with asymptomatic placenta praevia (no bleeding or contractions) can be cared for as outpatients with similar outcomes compared to hospitalisation, and at lower cost [5]. Numerous factors influence the chances of low-lying placenta or placenta praevia persisting until delivery, such as prior caesarean section [43], the distance between the placental edge and the internal os, and the thickness of the placental edge [4]. These parameters can be useful in tailoring individual woman's needs.	Evidence level 4

#### 4.5. Is there a place for cervical cerclage in women with placenta praevia or a low-lying placenta?

The use of cervical cerclage to reduce bleeding and prolong pregnancy is not supported by sufficient evidence to recommend its use outside of a clinical trial.	✓
The Cochrane systematic review by Nielson <sup>61</sup> on the impact of cerclage in women diagnosed as having, or being likely to have, placenta praevia included two small RCTs (n=25 and 36) comparing cervical cerclage versus no cerclage. There may be a reduction in preterm births before 34 weeks of gestation (RR 0.45, 95% CI 0.23–0.87), but this evidence is not robust enough to recommend its use outside of clinical trials.	Evidence level 1-

There have been no new trials looking at this issue since the last update of this guideline.

#### 4.6 In what circumstances, and at what gestation, should women be offered antenatal corticosteroids?

A single course of antenatal corticosteroid therapy is recommended between 34 <sup>+0</sup> and 35 <sup>+6</sup> weeks of gestation for pregnant women with a low-lying placenta or placenta praevia and is appropriate prior to 34 <sup>+0</sup> weeks of gestation in women at higher risk of preterm birth. [New 2018]	✓
---	---



A large case – control study found that neonatal morbidities in women with placenta praevia include an increased risk of lower 5-minute Apgar scores, neonatal intensive care unit (NICU) admission, anaemia, respiratory distress syndrome, mechanical ventilation and intraventricular haemorrhage [64]. There is no evidence, however, that neonates born after pregnancies with placenta praevia are more likely to be small for gestational age when compared to non-praevia controls [65].	Evidence level 2++
Compared with placebo or no treatment with antenatal corticosteroids (betamethasone, dexamethasone or hydrocortisone), antenatal corticosteroids are associated with a reduction in the most serious adverse outcomes related to prematurity, including perinatal death (RR 0.72, 95% CI 0.58–0.89), respiratory distress syndrome (average RR 0.66, 95% CI 0.56–0.77), intraventricular haemorrhage (average RR 0.55, 95% CI 0.40–0.76) and necrotising enterocolitis (RR 0.50, 95% CI 0.32–0.78) [66].  The 2016 RCT has found that the administration of betamethasone to women with a singleton pregnancy at risk for late preterm delivery (34 <sup>+0</sup> to 36 <sup>+5</sup> weeks of gestation) significantly reduces the rate of neonatal respiratory complications [67].	Evidence level 1+
A decision analytic model designed to compare total maternal and neonatal quality-adjusted life years for delivery of women with placenta praevia at 34 <sup>+0</sup> to 36 <sup>+6</sup> weeks of gestation indicated that corticosteroids administration at 35 <sup>+5</sup> weeks of gestation followed by planned delivery at 36 weeks of gestation optimizes maternal and neonatal outcomes [69].	Evidence level 4

#### 4.7. Is there a place for the use of tocolytics in women presenting with symptomatic low-lying placenta or placenta praevia, who are in suspected preterm labour?

Tocolysis for women presenting with symptomatic placenta praevia or a low-lying placenta may be considered for 48 hours to facilitate administration of antenatal corticosteroids. [New 2018]	C
If delivery is indicated based on maternal or fetal concerns, tocolysis should not be used in an attempt to prolong gestation. [New 2018]	C
A systematic review to determine if the prolonged (48 hours or more) use of tocolytics in women with symptomatic preterm placenta praevia improves perinatal outcome identified two retrospective studies (total, n=217) and one RCT (n=60) [69]. The results of the RCT showed that pregnancy can be prolonged for more than 7 days with continued tocolytics (OR 3.10, 95% CI 1.38–6.96). When combined with the data of retrospective studies, the results did not reach significance (OR 1.19, 95% CI 0.63–2.28). The RCT was judged inadequately compliant with the Consolidated Standards of Reporting Trials statement.	Evidence level 1-
A randomised, double-blind, placebo-controlled multicentre trial including 109 women at 24 <sup>+0</sup> to 33 <sup>+6</sup> weeks with at least one episode of placenta praevia bleeding and intact membranes has shown that there was no difference in the prolongation of pregnancy between the nifedipine (n=54) and placebo (n=55) groups [70]. Adverse perinatal outcomes were comparable between groups.	Evidence level 1+

#### 4.8. At what gestation should planned delivery occur?

Late preterm (34 <sup>+0</sup> to 36 <sup>+6</sup> weeks of gestation) delivery should be considered for women presenting with placenta praevia or a low-lying placenta and a history of vaginal bleeding or other associated risk factors for preterm delivery. [New 2018]	C
Delivery timing should be tailored according to antenatal symptoms and, for women presenting with uncomplicated placenta praevia, delivery should be considered between 36 <sup>+0</sup> and 37 <sup>+0</sup> weeks of gestation. [New 2018]	C
As the risk of major haemorrhage increases rapidly after 36 weeks of gestation, expert opinions have highlighted that decisions regarding timing of delivery must be individualised and suggest that on the basis of the limited data available, women with uncomplicated placenta praevia should undergo scheduled birth by caesarean section between 36 and 37 weeks of gestation [68,71,72].	Evidence level 4
The risks of bleeding, labour, or bleeding and labour leading to the need for emergency delivery increase with advancing gestational age, whereas the risks of morbidity associated with prematurity decrease [4,5]. The risk of an emergent bleed associated with placenta praevia has been reported to be 4.7% by 35 weeks of gestation, 15% by 36 weeks of gestation, 30% by 37 weeks of gestation and 59% by 38 weeks of gestation [73].	Evidence level 2-
A US population-based cohort study using the Centers for Disease Control and Prevention's Linked Birth and Infant Death data files has evaluated the effects of delivering placenta praevia at 35, 36 and 37 weeks of gestation on the risk of several neonatal outcomes [74]. Compared with neonates born at 38 weeks of gestation, those delivered at 35, 36 and 37 weeks of gestation have no greater odds of meconium passage, fetal distress, fetal anaemia, neonatal seizures, increased ventilator needs or infant death at 1 year. However, aOR odds of 5-minute Apgar scores of less than 7 are greater at 35 and 36 weeks of gestation (aOR 3.33, 95% CI 1.71–6.47; and aOR 2.17, 1.11–4.22, respectively) as are odds of NICU admission rates (aOR 2.25, 95% CI 2.01–2.50; and aOR 1.57, 1.38–1.76, respectively).	Evidence level 2+

#### 4.9. In what situations is vaginal delivery appropriate for women with a low-lying placenta?

In women with a third trimester asymptomatic low-lying placenta the mode of delivery should be based on the clinical background, the woman's preferences, and supplemented by ultrasound findings, including the distance between the placental edge and the fetal head position relative to the leading edge of the placenta on TVS. [New 2018]	D
--	---

Women presenting with a placental edge less than 20 mm from the internal os in the third trimester are more likely to need delivery by caesarean section when the placental edge is thicker (over 10 mm) [75,76] and/or contains a sponge-like echo [77] or marginal 'sinus' [78]. These additional ultrasound features are poorly defined, not routinely assessed in UK practice and the success rates of vaginal delivery when the placental edge is between 10 and 20 mm from the internal os vary widely (56% and 93%, respectively) [79–82]. The corresponding studies are small, observational and retrospective, making a recommendation for a specific mode of delivery based on ultrasound findings difficult.	Evidence level 2-
---	-------------------

## 5. Optimising the delivery of women with placenta praevia

Prior to delivery, all women with placenta praevia and their partners should have a discussion regarding delivery. Indications for blood transfusion and hysterectomy should be reviewed and any plans to decline blood or blood products should be discussed openly and documented.	✓
Placenta praevia and anterior low-lying placenta carry a higher risk of massive obstetric haemorrhage and hysterectomy. Delivery should be arranged in a maternity unit with on-site blood transfusion services and access to critical care.	D
Women with atypical antibodies form a particularly high-risk group and the care of these women should involve discussions with the local haematologist and blood bank.	D
Prevention and treatment of anaemia during the antenatal period is recommended for women with placenta praevia or a low-lying placenta as for any pregnant woman.	D
General procedures for discussing and obtaining consent for caesarean section are described in detail in RCOG Consent Advice No. 7: <i>Caesarean section</i> [83].	Evidence level 4
Women having a caesarean section for placenta praevia are at increased risk of blood loss of more than 1000 ml compared with women having a caesarean section for other indications (RR 3.97, 95% CI 3.24–4.85) [84]. Women with anterior placenta are at increased risk of blood loss [85]. Placenta praevia covering the internal cervical os and anterior placentation are independent risk factors (OR 4.1 and OR 3.5, respectively) for massive haemorrhage during caesarean section [85]. A US case – control study from the National Institute of Child Health and Human Development (NICHD) Maternal-Fetal Medicine Units (MFMU) Network Caesarean Section Registry has shown that maternal haemorrhagic morbidity is more common in women with praevia (19% versus 7%, adjusted RR 2.6, 95% CI 1.9–3.5) and the main factors associated with maternal haemorrhage include pre-delivery anaemia, thrombocytopenia, diabetes and magnesium use [86].	Evidence level 2++
The risk of massive haemorrhage together with the possibility of needing a blood transfusion has been estimated to be approximately 12 times more likely in caesarean section for placenta praevia than in caesarean delivery for other indications [87,88]. Similarly to uncomplicated pregnancies, women with placenta praevia should be screened for anaemia and investigated if their haemoglobin levels are outside the normal UK range (110 g/l at first visit and 105 g/l at 28 weeks of gestation) [36]. Iron supplementation should be implemented if indicated.  For women at high risk of emergency transfusion, such as those presenting with placenta praevia and with no clinically significant alloantibodies, it has been recommended that group and screen samples should be sent once a week to exclude or identify any new antibody formation and to keep blood available if necessary for delivery. However, this should be at the discretion of the team responsible and managed according to local facilities [88].	Evidence level 4

## 6. Delivery for women with placenta praevia or a low-lying placenta

### 6.1. What grade of obstetrician and anaesthetist should attend the caesarean delivery of a woman with placenta praevia?

As a minimum requirement for a planned caesarean section for a woman with placenta praevia, the surgical procedure should be carried out by an appropriately experienced operator. [New 2018]	✓
In cases of planned caesarean section for placenta praevia or a low-lying placenta, a senior obstetrician (usually a consultant) and senior anaesthetist (usually a consultant) should be present within the delivery or theatre suite where the surgery is occurring.	✓
When an emergency arises, the senior obstetrician and senior anaesthetist should be alerted immediately and attend urgently.	✓
Maternal complications at caesarean section increase when the primary surgeon is a trainee rather than an experienced surgeon [89]. Placenta praevia is often associated with additional complications, including fetal malpresentation (transverse or breech presentation) requiring complex intraoperative manoeuvres to deliver the baby [90].	Evidence level 4

### 6.2. What anaesthetic procedure is most appropriate for women having a caesarean section for placenta praevia?

Regional anaesthesia is considered safe and is associated with lower risks of haemorrhage than general anaesthesia for caesarean delivery in women with placenta praevia or a low-lying placenta. Women with anterior placenta praevia or a low-lying placenta should be advised that it may be necessary to convert to general anaesthesia if required and asked to consent to this. [New 2018]	D
--	---

There is insufficient evidence to support one technique over another and there have been no new trials since the previous version of this guideline.

An RCT of regional versus general anaesthesia for placenta praevia, including women with placenta accreta, has indicated that blood transfusion requirements (although not estimated blood loss) are greater in the general anaesthetic group [91].	Evidence level 1-
A 4-year observational study at 19 US academic centres of women undergoing caesarean delivery found that the risk factors for haemorrhage-related morbidity are increased in those undergoing general anaesthesia [92].	Evidence level 2-
The recent case – control study from the NICHD/MFMU Network Cesarean Section Registry found general anaesthesia to be one of the main factors associated with maternal haemorrhage in women with placenta praevia [86].	Evidence level 2++

### 6.3. What blood products should be available?

Close liaison with the hospital transfusion laboratory is essential for women presenting with placenta praevia or a low-lying placenta. [New 2018]	✓
Rapid infusion and fluid warming devices should be immediately available. [New 2018]	✓
Cell salvage is recommended for women where the anticipated blood loss is great enough to induce anaemia, in particular, in women who would decline blood products.	D
Red cells, fresh frozen plasma, and cryoprecipitate or fibrinogen concentrate are all kept by blood banks supplying obstetric units. If the haemoglobin is less than 70 g/l in the postoperative period, where there is no ongoing or threat of bleeding, the decision to transfuse should be made on an informed individual basis [88]. In an extreme situation and when the blood group is unknown, group O rhesus D-negative red cells should be given [88]. Further recommendations are provided in RCOG Green-top Guideline No. 52 <i>Prevention and Management of Postpartum Haemorrhage</i> [87].	Evidence level 2++
There is no evidence to support the use of autologous blood transfusion for placenta praevia [89].	
Cell salvage was not often used previously in obstetrics because of the perceived risk of amniotic fluid embolism or induction of maternal alloimmunisation. No definite cases of amniotic fluid embolism have been reported so far and the risks of cell salvage in the obstetric population parallel those in the nonpregnant population [93,94].	

### 6.4. What surgical approach should be used for women with placenta praevia or a low-lying placenta?

Consider vertical skin and/or uterine incisions when the fetus is in a transverse lie to avoid the placenta, particularly below 28 weeks of gestation. [New 2018]	✓
Consider using preoperative and/or intraoperative ultrasonography to precisely determine placental location and the optimal place for uterine incision. [New 2018]	D
If the placenta is transected during the uterine incision, immediately clamp the umbilical cord after fetal delivery to avoid excessive fetal blood loss. [New 2018]	D
If pharmacological measures fail to control haemorrhage, initiate intrauterine tamponade and/or surgical haemostatic techniques sooner rather than later. Interventional radiological techniques should also be urgently employed where possible. [New 2018]	C
Early recourse to hysterectomy is recommended if conservative medical and surgical interventions prove ineffective. [New 2018]	D
In cases of anterior placenta praevia, cutting through the placenta is often associated with increased maternal bleeding. A retrospective cohort study found that avoiding incision of the anterior placenta praevia after 24 weeks of gestation reduces the need for maternal blood transfusion during or after caesarean delivery [95].	Evidence level 2-
A 'J'-shaped uterine incision has been evaluated in women presenting with placenta praevia in a small retrospective study and shown to decrease intraoperative blood loss and facilitate the delivery of the fetus [96].	
Intrauterine balloon tamponade, different types of compression sutures and uterine artery occlusion techniques have been increasingly used since the previous version of the guideline in women with placenta praevia to control, reduce or stop intraoperative bleeding and PPH. Case series on the use of intrauterine hydrostatic balloon catheters, including the Bakri balloon [97–101], the BT-Cath® balloon [102] or the Sengstaken–Blakemore tube [103], in women with placenta praevia have reported success in controlling PPH ranging from 75% to 88%.	Evidence level 3
Factors associated with the failure of Bakri balloon tamponade for placenta praevia include prior caesarean section, anterior placentation, thrombocytopenia and/or coagulopathy at the time of insertion, and a PPH volume of more than 500 ml within the first 1 hour of placement [99].	Evidence level 2++
Uterine compressive and endouterine sutures are well established techniques for the control of haemorrhage following atonic PPH. The best known suture technique was described by B-Lynch in 1997. 104 A combined method of B-Lynch suture and the intrauterine balloon has also been successfully used in preventing PPH in placenta praevia [105].	Evidence level 3
Intraoperative interventional radiological techniques, including transarterial embolization [106] and temporary balloon occlusion [107] of the internal iliac arteries, have also been successfully used to prevent and control haemorrhage in placenta praevia and should be considered when available. Follow-up studies of women who have undergone arterial embolisation for control of PPH suggest that the intervention does not impair subsequent menstruation and fertility [108–110].	

## 7. Antenatal diagnosis and outcome of women with placenta accreta spectrum

### 7.1. What are the risk factors for women with placenta accreta spectrum?

The major risk factors for placenta accreta spectrum are history of accreta in a previous pregnancy, previous caesarean delivery and other uterine surgery, including repeated endometrial curettage. This risk rises as the number of prior caesarean sections increases. [New 2018]	B
Women requesting elective caesarean delivery for non-medical indications should be informed of the risk of placenta accreta spectrum and its consequences for subsequent pregnancies. [New 2018]	✓

All epidemiological studies of the last 2 decades have shown a direct association between the increase in caesarean deliveries and the incidence of placenta accreta spectrum (abnormally adherent and invasive placenta) in subsequent pregnancies worldwide [111–121]. The 2016 Nordic Obstetric Surveillance Study found that the risk of invasive placentation increases seven-fold after one prior caesarean section [117].	Evidence level 2+
A meta-analysis of five cohorts and 11 case — control studies reported a summary OR of 1.96 (95% CI 1.41–2.74) for placenta accreta spectrum after a caesarean section [24].	Evidence level 2++
The risk of placenta accreta spectrum increases with the number of previous caesarean sections. A systematic review reported an increase in the incidence of accreta placentation from 3.3–4.0% in women with placenta praevia and no previous caesarean delivery, to 50–67% in women with three or more caesarean deliveries [25]. When stratified for the number of previous caesarean sections, the OR for placenta accreta spectrum in a subsequent pregnancy ranges between 8.6 (95% CI 3.536–21.078) [111] and 17.4 (95% CI 9.0–31.4) for two previous caesarean sections, and 55.9 (95% CI 25.0–110.3) for three or more caesarean sections [120].	
Placenta praevia is another important risk factor for placenta accreta spectrum (see Appendix II). A large multicentre US cohort study noted that for women presenting with placenta praevia and prior caesarean section the risk of accreta placentation is 3%, 11%, 40%, 61% and 67% for one, two, three, four, and five or more caesarean deliveries, respectively [112]. The national case — control study using the UK Obstetric Surveillance System found that the incidence of placenta accreta spectrum increases from 1.7 per 10 000 women overall to 577 per 10 000 in women with both a previous caesarean section and placenta praevia [113].	Evidence level 2+
Other additional risk factors include maternal age [110, 113, 117, 120] and ART, in particular in vitro fertilization [113, 120, 122–125]. Advanced maternal age (35 years or more) in women without a previous caesarean section increases the aOR by 1.30 (95% CI 1.13–1.50) for every 1-year increase in age [113].	Evidence level 2-
Placenta accreta spectrum is not exclusively a consequence of caesarean delivery. Other surgical trauma to the integrity of the uterine endometrium and/or superficial myometrium, such as those following uterine curettage, manual removal of the placenta, postpartum endometritis or myomectomy, has been associated with accreta placentation in subsequent pregnancies [1, 12, 13]. Overall, the aOR for placenta accreta spectrum after previous uterine surgery is 3.40 (95% CI 1.30–8.91) [113].	Evidence level 2+
The development of placenta accreta spectrum has also been reported in women with no surgical history but presenting with a uterine pathology, such as bicornuate uterus, adenomyosis, submucous fibroids and myotonic dystrophy [1, 12, 13].	Evidence level 3
More recently, there has been an increase in reports describing implantation into deficient caesarean section scars and mounting evidence that a caesarean scar pregnancy diagnosed in early pregnancy can evolve into an abnormally adherent or invasive placenta in the second half of pregnancy [126–130]. A caesarean scar pregnancy can be diagnosed using TVS from the second month of pregnancy using specific ultrasound criteria [129, 130]. In the last decade, the number of reported cases of caesarean scar pregnancy has increased due to improved awareness of the condition, widespread use of ultrasound scanning in early pregnancy and an increase in the number of prior caesarean sections. The outcome of caesarean scar pregnancy depends on the amount of definitive placenta developing inside the scar and depth of villous invasion. Further data are required to establish the relationship between a first trimester scar pregnancy and the development of invasive placentation.	Evidence level 3

### 7.2. How can placenta accreta spectrum be suspected and diagnosed antenatally?

Antenatal diagnosis of placenta accreta spectrum is crucial in planning its management and has been shown to reduce maternal morbidity and mortality. [New 2018]	D
Previous caesarean delivery and the presence of an anterior low-lying placenta or placenta praevia should alert the antenatal care team of the higher risk of placenta accreta spectrum.	D

Maternal complications in placenta accreta spectrum are primarily the result of massive haemorrhage [5]. Median estimated blood loss in cohorts of placenta accreta spectrum ranges from 2000 to 7800 ml and the median number of units of blood transfused is 5 units [131]. Antenatal diagnosis of placenta accreta spectrum reduces maternal peripartum haemorrhage and morbidity [20, 132–135].	Evidence level 4
Population studies have shown that placenta accreta spectrum remains undiagnosed before delivery in one-half [136] to two-thirds of cases [120]. In a series from specialist centres, approximately one-third of cases of placenta accreta were not diagnosed during pregnancy [137].	Evidence level 2+
Multidisciplinary management in a maternity unit with access to maternal and neonatal intensive care is often required for women with placenta accreta spectrum [21, 22, 135, 138]. For such care to be organised, the diagnosis must be made antenatally.	Evidence level 4



<i>7.2.1. Ultrasound screening and diagnosis of placenta accreta spectrum</i>	
Ultrasound imaging is highly accurate when performed by a skilled operator with experience in diagnosing placenta accreta spectrum. [New 2018]	C
Refer women with any ultrasound features suggestive of placenta accreta spectrum to a specialist unit with imaging expertise. [New 2018]	B
Women with a history of previous caesarean section seen to have an anterior low-lying placenta or placenta praevia at the routine fetal anomaly scan should be specifically screened for placenta accreta spectrum. [New 2018]	D
Numerous ultrasound imaging techniques have been reported over the years, including greyscale imaging and colour Doppler imaging (CDI), and/or three-dimensional power Doppler sonography [16, 17, 139–141]. In 2016, the European Working Group on Abnormally Invasive Placenta proposed a standardised description of ultrasound signs (see Appendix III) used for the prenatal diagnosis of placenta accrete [140] and the International Abnormally Invasive Placenta Expert Group produced a proforma protocol for the ultrasound assessment [141].	Evidence level 4
<p>A systematic review and meta-analysis of 23 ultrasound studies including 3707 pregnancies at risk of placenta accreta found that the overall performance of ultrasound when performed by skilled operators was very good with a sensitivity of 90.72% (95% CI 87.2–93.6), specificity of 96.94% (95% CI 96.3–97.5) and diagnostic OR of 98.59 (95% CI 48.8–199.0). Among the different ultrasound signs, abnormality of the uterus – bladder interface had the best specificity of 99.75% (95% CI 99.5–99.9) for the prediction of placenta accreta. Abnormal vascularity on CDI had the best predictive accuracy with a sensitivity of 90.74% (95% CI 85.2–94.7), specificity of 87.68% (95% CI 84.6–90.4) and diagnostic OR of 69.02 (95% CI 22.8–208.9) [142].</p> <p>A 2017 systematic review and meta-analysis using the standardised ultrasound signs (see Appendix III) has shown that in women presenting with placenta praevia and history of prior caesarean section, the performance of ultrasound for the antenatal detection of placenta accreta spectrum is even higher with a sensitivity of 97.0% (95% CI 93.0–99.0), specificity of 97.0% (95% CI 97.0–98.0) and diagnostic OR of 228.5 (95% CI 67.2–776.9) in prospective studies [143]. Placental lacunae give the placenta a 'moth-eaten' appearance on greyscale imaging and the increased vascularity of the placental bed with large feeder vessels entering the lacunae are the most common ultrasound signs associated with placenta accrete spectrum [16, 17, 142, 143].</p> <p>Determining the depth and lateral extension of placental invasion is helpful for planning the individual care of women diagnosed with placenta accreta spectrum [16, 17, 144]. No ultrasound sign or a combination of ultrasound signs have so far been found to be specific to the depth of placenta accreta spectrum to provide an accurate differential diagnosis between adherent and invasive accreta placentalisation [16]. This may be due to the wide heterogeneity in terminology used to describe the grades of placenta accrete spectrum, differences in study design with most studies not reporting detailed data on clinical diagnosis at birth and/or on histopathology examination, and many studies having included cases of placental retention in their cohort with no evidence of abnormal villous adherence or invasion.</p>	Evidence level 2+
As the vast majority of placenta accreta spectrum are now the consequence of low placentalisation into a previous caesarean section scar, TVS has an important role in the early diagnosis, follow-up, differential diagnosis between adherent and invasive accreta placentalisation, and management of placenta accrete spectrum [143].	Evidence level 4
<i>7.2.2. Is there a role for magnetic resonance imaging (MRI) in the diagnosis of placenta accreta spectrum?</i>	
Clinicians should be aware that the diagnostic value of MRI and ultrasound imaging in detecting placenta accreta spectrum is similar when performed by experts. [New 2018]	C
MRI may be used to complement ultrasound imaging to assess the depth of invasion and lateral extension of myometrial invasion, especially with posterior placentalisation and/or in women with ultrasound signs suggesting parametrial invasion.	✓
MRI has been increasingly used for the prenatal diagnosis of placenta accrete [145–149]. The main MRI features of placenta accreta include abnormal uterine bulging, dark intraplacental bands on T2-weighted imaging, heterogeneous signal intensity within the placenta, disorganised vasculature of placenta and disruption of the uteroplacental zone. A systematic review has found that most studies are of a small sample size and thus, sensitivity and specificity of MRI in diagnosing placenta accreta varies widely between 75% and 100%, and 65% and 100%, respectively [148].	Evidence level 2++
Two systematic reviews and meta-analyses have found that the diagnostic value of ultrasound imaging and MRI in detecting placenta accreta spectrum is similar. The first review [147] included 13 studies and reported a sensitivity of 83% (95% CI 77–88), specificity of 95% (95% CI 93–96) and detection OR of 63.41 (95% CI 29.04–138.48) for ultrasound, compared with a sensitivity of 82% (95% CI 72–90), specificity of 88% (95% CI 81–94) and detection OR of 22.95 (95% CI 3.19–165.11) for MRI. The second review (2014) [148] included 18 studies and found that the overall diagnostic accuracy of MRI has a sensitivity of 94.4% (95% CI 86.0–97.9), specificity of 84.0% (95% CI 76.0–89.8) and diagnostic OR of 89.0 (95% CI 22.8–348.1). The latter review also found that MRI has high predictive accuracy in assessing both the depth and topography of placental invasion.	Evidence level 2++
The use of intravenous gadolinium injection may increase the sensitivity and specificity of MRI in the diagnosis of the invasive forms of placenta accreta spectrum but the evidence on long-term fetal safety is limited [149]. Furthermore, the experience of the radiologists remains an independent factor in the diagnostic accuracy of MRI.	Evidence level 4



### 7.3. Where should women with placenta accreta spectrum be cared for?

Women diagnosed with placenta accreta spectrum should be cared for by a multidisciplinary team in a specialist centre with expertise in diagnosing and managing invasive placentation. [New 2018]	✓
Delivery for women diagnosed with placenta accreta spectrum should take place in a specialist centre with logistic support for immediate access to blood products, adult intensive care unit and NICU by a multidisciplinary team with expertise in complex pelvic surgery. [New 2018]	D

<p>More data have become available since the last version of this guideline on the specific management of placenta accreta spectrum. Overall, women with accreta placentation should be cared for according to the risks of severe maternal bleeding and premature delivery. Placenta percreta can be associated with major prenatal complications from early in pregnancy, such as uterine rupture [150–152] and bladder involvement with associated life-threatening haemorrhage [153–155].</p> <p>A 2015 expert review has suggested that caesarean delivery of women at high risk and/or diagnosed prenatally with placenta accreta spectrum, in particular its invasive forms, should occur in a specialist centre with multidisciplinary expertise and experience in managing complex pelvic surgery, and with access to an adult intensive care unit and NICU [135].</p>	Evidence level 4
A retrospective cohort study of 77 women with suspected placenta accreta found that women who delivered prior to a planned delivery date were significantly more likely to have had vaginal bleeding and uterine activity when compared with women who had a scheduled delivery [20]. Each episode of antenatal vaginal bleeding is associated with an increased risk of unscheduled delivery (aOR 3.8, 95% CI 1.8–7.8) and the risk increases when associated with preterm prelabour rupture of membranes.	Evidence level 2-
Considering the higher frequency of placenta praevia in the accreta group [143, 156], these results are likely to be influenced by the perinatal complications of placenta praevia. Surveys of healthcare providers in the US and Canada have highlighted widely varied approaches to virtually every aspect of care for placenta accreta spectrum [157–160]. Similarly, a recent online survey completed by members of the expert panel for the perinatal management of placenta accreta spectrum disorders for the International Federation of Gynecology and Obstetrics (FIGO) has found wide variation in global practices [161].	Evidence level 4
There is increasing evidence from retrospective cohort studies from the USA that women with placenta accreta spectrum diagnosed prenatally, cared for by a specialist multidisciplinary team, are less likely to require large volume blood transfusion and reoperation within 7 days of delivery for bleeding complications compared with women cared for by non-multidisciplinary standard obstetric care without a specific protocol [21, 22, 135, 138, 162, 163]. Women admitted at 34 weeks of gestation and delivered between 34 and 35 weeks of gestation by a specialist multidisciplinary team have a significantly lower emergency surgery rate than those not cared for by such a team (23% versus 64%; $P=0.001$ ) despite a similar median gestational age at delivery (34 (16–39) weeks versus 34 (19–40) weeks; $P=0.50$ , respectively) [21]. In addition, maternal outcomes are improved over time with increasing experience within a well-established multidisciplinary team performing two to three cases per month [22]. Very few of these studies provide data on the differential clinical diagnosis between abnormally adherent and abnormally invasive accreta, or detailed pathologic confirmation of the depth and lateral extension of villous myometrial invasion.	Evidence level 2-

### 7.4. When should delivery be planned for women with placenta accreta spectrum?

In the absence of risk factors for preterm delivery in women with placenta accreta spectrum, planned delivery at 35 <sup>+0</sup> to 36 <sup>+6</sup> weeks of gestation provides the best balance between fetal maturity and the risk of unscheduled delivery. [New 2018]	✓
--	---

<p>Similarly to placenta praevia, clinical factors should be considered when determining the timing of administration of antenatal corticosteroids and the optimal gestational age for delivery in women with placental accrete [164, 165]. There are currently no RCTs or well-controlled observational studies to guide best practice in delivery timing of placenta accreta spectrum.</p> <p>In cases of suspected placenta accreta spectrum, where significant blood loss and caesarean hysterectomy is anticipated, delivery at between 34 and 35 weeks of gestation has been proposed in order to avoid emergency delivery, which still occurs about 20% of the time even in scheduled cases [164, 166]. A 2010 decision analysis supports this approach based on the increasing likelihood of emergency delivery as pregnancy goes beyond 34 weeks of gestation [167].</p>	Evidence level 4
The data of three recent single institution retrospective cohort studies of women with prior caesarean delivery diagnosed prenatally with placenta accreta have indicated that in the absence of risk factors for preterm delivery, it is safe to plan the delivery at 36 weeks of gestation. The first study included 103 women delivered between 1982 and 2002 and found that the mean gestational age at delivery is 33 <sup>+5</sup> weeks of gestation in cases of deep placental invasion (increta and percreta) compared with 35 <sup>+2</sup> weeks of gestation in the superficial adherent group [168]. The second study of 216 women found that urgent delivery for bleeding decreased significantly with advancing gestation [169]. Most women were delivered at 36 weeks of gestation or greater, with nearly 90% in the absence of bleeding complications. The third study of 84 women who had reached 34 <sup>+0</sup> weeks of gestation with a suspected praevia accreta found that those with no risk factors for preterm birth are at low risk for an unscheduled delivery prior to 36 weeks of gestation [170].	Evidence level 4

## 8. Planning delivery of women with suspected placenta accreta spectrum

Once the diagnosis of placenta accreta spectrum is made, a contingency plan for emergency delivery should be developed in partnership with the woman, including the use of an institutional protocol for the management of maternal haemorrhage. [New 2018]	✓
---	---

Due to a lack of RCTs or well-controlled observational studies, the optimal management of placenta accrete spectrum remains undefined and is determined by the expertise available, the depth and lateral extension of the accreta portion of the placenta, the presence of an associated placenta praevia, radiological findings, the medical and surgical comorbidities, and finally, the accessibility of a regional team focused on these patients.

The main risk associated with the delivery of placenta accreta spectrum is massive haemorrhage and its associated complications, such as coagulopathy, multisystem organ failure and death. Many women with placenta accreta spectrum require massive blood transfusion (8 units or more) and their median platelet count is lowest compared with other causes of massive PPH [171, 172].	Evidence level 2+
A review of 34 studies published between 1977 and 2012, including a total number of 508 617 deliveries and 865 cases of confirmed placenta accreta, found that the most significant maternal risks associated with delivery are the need for postpartum transfusion due to haemorrhage and peripartum hysterectomy. Maternal mortality remains rare, but significantly higher than among matched postpartum controls [122].	Evidence level 4
Transfusions in placenta accreta spectrum should be guided by a national and/or institutional protocol for the management of PPH [87,88].	

### 8.1. What should be included in the consent form for caesarean section in women with suspected placenta accreta spectrum?

Any woman giving consent for caesarean section should understand the risks associated with caesarean section in general, and the specific risks of placenta accreta spectrum in terms of massive obstetric haemorrhage, increased risk of lower urinary tract damage, the need for blood transfusion and the risk of hysterectomy.	✓
Additional possible interventions in the case of massive haemorrhage should also be discussed, including cell salvage and interventional radiology where available. [New 2018]	
Any woman with suspected placenta accreta spectrum should meet with a senior obstetrician in the antenatal period. The different risks and treatment options should have been discussed and a plan agreed, which should be reflected clearly in the consent form and medical record. This should include standard discussion for the caesarean section procedure [83] and whether conservative management of the placenta or proceeding straight to hysterectomy is preferred in the situation where increta or percreta is confirmed at surgery.	Evidence level 4
Where available, cell salvage should be considered. If the woman refuses donor blood transfusion, it is recommended [88] that she be transferred to a unit with a cell saver.	

### 8.2 What healthcare professionals should be involved?

The elective delivery of women with placenta accreta spectrum should be managed by a multidisciplinary team, which should include senior anaesthetists, obstetricians and gynaecologists with appropriate experience in managing the condition and other surgical specialties if indicated. In an emergency, the most senior clinicians available should be involved.	✓
Following the previous version of the guideline, the National Patient Safety Agency in collaboration with the RCOG and the Royal College of Midwives set up an expert working group to develop a care bundle for placenta accrete [173]. Six elements of good care were agreed upon. The care bundle was then tested in six units over a 5-month pilot study period and it was found to be both achievable and practical. Clinical outcomes were monitored, confirming the high morbidity associated with this condition.	Evidence level 4

The six elements considered to be reflective of good care are:

- Consultant obstetrician planning and directly supervising delivery.
- Consultant anaesthetist planning and directly supervising anaesthesia at delivery.
- Blood and blood products available.
- Multidisciplinary involvement in preoperative planning.
- Discussion and consent, including possible interventions (such as hysterectomy, leaving the placenta in situ, cell salvage and interventional radiology).
- Local availability of a level 2 critical care bed.

The 2015 MBRRACE report from the Confidential Enquiry into Maternal Deaths in the UK has indicated that despite increasing numbers of women at risk from placenta accreta spectrum following previous caesarean section, only one death occurred in a woman who had a placenta praevia percreta and history of two previous caesarean sections [174]. There were no deaths from unexpected placenta accreta found at caesarean section, suggesting that previous recommendations regarding imaging and preparations for women with placenta praevia and a previous caesarean section have been followed [175].	Evidence level 2++
A 2015 single centre retrospective cohort study of the effectiveness of a standardised operative approach in 98 cases of histologically confirmed placenta accreta supports the early presence of a gynaecological surgeon and oncologist at delivery and demonstrates that a 'call if needed' approach is not acceptable for these complex cases [176].	Evidence level 2+
The American College of Obstetricians and Gynecologists (ACOG) guidelines highlight that to enhance patient safety, it is important that the delivery be performed by an experienced obstetric team that includes an obstetric surgeon, with other surgical specialists, such as urologists, general surgeons, and gynaecological surgeons and oncologists, available if necessary [165].	Evidence level 4

### 8.3. What anaesthetic is most appropriate for delivery?

The choice of anaesthetic technique for caesarean section for women with placenta accrete spectrum should be made by the anaesthetist conducting the procedure in consultation with the woman prior to surgery.	✓
The woman should be informed that the surgical procedure can be performed safely with regional anaesthesia but should be advised that it may be necessary to convert to general anaesthesia if required and asked to consent to this. [New 2018]	D
Both general and regional anaesthetic techniques have been shown to be safe for surgical procedures required for the delivery of placenta accreta spectrum; the judgment of which type of technique to be used should be made on an individual basis [166].	Evidence level 4

There is insufficient evidence to support one technique over another and there have been no new trials since the previous version of this guideline.

### 8.4. Optimising the delivery of women with placenta accreta spectrum

There are no RCTs comparing different surgical approaches for placenta accreta spectrum suspected antenatally. Both conservative and radical surgical approaches can be associated with a high maternal morbidity although the value of an experienced team in a specialist centre decreases the risk significantly [21,22,135,138,162,163].	Evidence level 4
--	------------------

<i>8.4.1. What surgical approach should be used for women with placenta accreta spectrum?</i>	
Caesarean section hysterectomy with the placenta left in situ is preferable to attempting to separate it from the uterine wall.	C
When the extent of the placenta accreta is limited in depth and surface area, and the entire placental implantation area is accessible and visualised (i.e. completely anterior, fundal or posterior without deep pelvic invasion), uterus preserving surgery may be appropriate, including partial myometrial resection. [New 2018]	✓
Uterus preserving surgical techniques should only be attempted by surgeons working in teams with appropriate expertise to manage such cases and after appropriate counselling regarding risks and with informed consent. [New 2018]	D
There are currently insufficient data to recommend the routine use of ureteric stents in placenta accreta spectrum. The use of stents may have a role when the urinary bladder is invaded by placental tissue (see section 8.4.2). [New 2018]	C

The choice of surgical technique will depend on the position of the placenta, the depth of invasion, and the parametrial extension of the placenta accreta spectrum as assessed by ultrasound and/or MRI before delivery, the visual assessment of the uterus at the time of surgery and the presenting clinical symptoms, i.e. bleeding or no bleeding [5].	Evidence level 4
The ACOG recommends planned, preterm caesarean section hysterectomy with the placenta left in situ as removal of a placenta accreta spectrum is associated with significant haemorrhagic morbidity [165]. In cases of high suspicion for accreta during caesarean delivery, the majority of members of the US Society of Maternal-Fetal Medicine (SMFM) and FIGO expert panel proceed with hysterectomy [157–161].	Evidence level 2++
Similarly, in a 2017 systematic review and meta-analysis on the diagnosis and outcome of placenta accreta, an elective or emergency caesarean hysterectomy was performed in 208 out of 232 (89.7%) cases [143].	Evidence level 2++
A retrospective study of 57 cases of suspected accreta demonstrated significantly reduced short-term morbidity if the placenta is left in place and hysterectomy is performed electively compared with attempting to remove the placenta first [177]. Attempting placental separation risks hysterectomy in up to 100% of cases as also confirmed by other authors [177,178].	Evidence level 2++
A case — control study of 49 women requiring a peripartum hysterectomy for massive haemorrhage, including 20 women presenting with placenta accreta, reported that the use of a vessel sealing device during surgery decreases the estimated blood loss, the need for massive blood transfusions, and does not increase operative time or complication rates [179].	Evidence level 2++

A systematic review found that uterus preserving surgery resulted in a secondary hysterectomy in 24/77 women (31%), maternal mortality in 2/55 women (4%), subsequent menstruation in 28/34 women (82%) and subsequent pregnancy in 19/26 women (73%) [180]. A more recent systematic review showed that uterus preserving surgery is associated with a success rate of 48/76 women (63.2%), a secondary hysterectomy in 23/76 women (30.0%), maternal mortality in 2/54 women (3.7%), subsequent menstruation in 20/37 women (81.1%) and subsequent pregnancy in 21/27 women (77.8%) [181].	Evidence level 2++
A small cohort study has shown that the introduction of the Triple-P procedure [perioperative placental localisation, pelvic devascularisation and placental non-separation] involving delivery of the fetus via transverse uterine incision above the upper border of the placenta, myometrial excision and reconstruction of the uterine wall reduces the rate of hysterectomy, PPH and duration of hospital stay in women with placenta accrete [182]. The incidence of postoperative complications of the Triple-P procedure depends on comorbidities and in particular, the placental position and the depth of villous invasion [183]. Small case series have also reported on the successful use of compression sutures and on using the cervix as a natural tamponade by inverting it into the uterine cavity, and suturing the anterior and/or the posterior cervical lips into the anterior and/or posterior walls of the lower uterine segment [184–187].	Evidence level 2++
A systematic review of peripartum surgical techniques used in placenta accreta spectrum has found that methotrexate (MTX) and uterus preserving surgical techniques are associated with a 16% unintentional urinary tract injury rate as opposed to 57% for standard hysterectomy and that use of ureteric stents reduces the risk of urologic injury [188].	Evidence level 2++
There are no RCTs on the use of ureteric stents in placenta accreta spectrum. Ureteric stents or catheters are more commonly used preoperatively in the USA where around 26% of the members of both the SMFM [158] and ACOG fellows [160] are using them in the management of suspected abnormally invasive placenta.	Evidence level 2++

#### 8.4.2. What surgical approach should be used for women with placenta percreta?

There is limited evidence to support uterus preserving surgery in placenta percreta and women should be informed of the high risk of peripartum and secondary complications, including the need for secondary hysterectomy. [New 2018]

D

The following four approaches have been described [136,158–160,164,166,189].

1. Primary hysterectomy following delivery of the fetus, without attempting placental separation.
2. Delivery of the fetus avoiding the placenta, with repair of the incision leaving the placenta in situ (see section 8.5).
3. Delivery of the fetus without disturbing the placenta, followed by partial excision of the uterine wall (placental implantation site) and repair of the uterus.
4. Delivery of the fetus without disturbing the placenta, and leaving it in situ, followed by elective secondary hysterectomy 3–7 days following the primary procedure.

There are no well-controlled observational studies, and therefore, no firm recommendations can be made.

Women with placenta percreta are more likely to require additional blood products and intensive care admission than women with placenta creta or increta [189]. The incidence of urological complications is also increased, including cystotomy and ureteric injury [190].	Evidence level 4
When the urinary bladder is invaded by placental tissue, preoperative cystoscopy and the placement of ureteric stents have been recommended [160,191]. Planned cystotomy can prevent extensive muscularis damage and bleeding from attempts at dissection [191].	
Filling the bladder to identify the bladder separation site, opening the bladder to identify percreta villous tissue and removal of the involved bladder area have also been recommended by different authors [160,164,192].	
Uterus preserving surgery is possible in placenta percreta as demonstrated in a cohort study of 71 women. A multidisciplinary surgical approach, including bilateral ligations of the anterior division of the iliac arteries before removing the placenta, was shown to be successful in controlling the bleeding and preserving the woman's uterus in around 90% of the cases, with 14% of urinary tract complications, most of which can be identified and repaired during caesarean section [193].	Evidence level 3
A review of 119 placenta percreta cases published in the international literature has shown that expectant management with the placenta left in situ is associated with severe long-term complications of haemorrhage and infections, including a 58% risk of secondary hysterectomy up to 9 months after the birth. Local resection appears to be associated with fewer complications within 24 hours postoperatively compared with hysterectomy or leaving the placenta in situ. However, a selection bias in the direction of less severe cases for the local resection technique may in part explain the lower complication rates with that approach [194].	Evidence level 4

### 8.5. Expectant management (leaving the placenta in situ)

Elective peripartum hysterectomy may be unacceptable to women desiring uterine preservation or considered inappropriate by the surgical team. In such cases, leaving the placenta in situ should be considered. [New 2018]	D
When the placenta is left in situ, local arrangements need to be made to ensure regular review, ultrasound examination and access to emergency care should the woman experience complications, such as bleeding or infection. [New 2018]	D
MTX adjuvant therapy should not be used for expectant management as it is of unproven benefit and has significant adverse effects. [New 2018]	C

Conservative management in placenta accreta spectrum, including in cases of placenta increta and percreta, is an option for women who desire to preserve their fertility. However, it is not recommended in women presenting with major bleeding as it is unlikely to be successful and risks delaying definitive treatment and increasing morbidity [5].	Evidence level 4
A retrospective multicentre study examined 167 women treated conservatively for placenta accreta in tertiary university hospital centres in France between 1993 and 2007. Conservative expectant management with part of the placenta left in situ was successful in 131 out of 167 cases (78.4%; 95% CI 71.4–84.4) [195]. One woman died of myelosuppression and nephrotoxicity related to MTX administration through the umbilical cord. Spontaneous placental resorption occurred in 87 out of 116 cases (75.0%; 95% CI 66.1–82.6), with a median delay from delivery of 13.5 weeks (range 4–60 weeks) [195].	Evidence level 2+
Women should be warned of the risks of chronic bleeding, sepsis, septic shock, peritonitis, uterine necrosis, fistula, injury to adjacent organs, acute pulmonary oedema, acute renal failure, deep venous thrombosis or pulmonary embolism [195]. Prophylactic antibiotics may be helpful in the immediate postpartum period to reduce the risk of infective complications [196].	Evidence level 4
An observational case series, including 24 women with placenta accreta left in situ after delivery and treated with MTX, reported placental delivery in 33.3% of the cases (spontaneously in 55%, and in 45% following dilatation and surgical evacuation) [197]. There was no control group of women who did not receive MTX and so it is unknown whether or not the MTX was clinically helpful. One woman did suffer liver damage and the risks of this therapy must be balanced against the unproven benefit.  The pattern of follow-up for the conservative management of placenta accreta spectrum is not supported by RCTs and is not stratified according to the depth and lateral extension of villous myometrial invasion. Some authors have reported cases where retained villous tissues have been removed after conservative management using hysteroscopic resection [198, 199] or high-intensity focused ultrasound [200]. In rare cases, a disseminated intravascular coagulation may develop requiring a secondary hysterectomy [201].	Evidence level 3

## 8.6. When is interventional radiology indicated?

Larger studies are necessary to determine the safety and efficacy of interventional radiology before this technique can be advised in the routine management of placenta accreta spectrum. [New 2018]	D
Women diagnosed with placenta accreta spectrum who decline donor blood transfusion should be cared for in a unit with an interventional radiology service.	

Since the publication of the last version of this guideline there have been several cohort studies describing the use of interventional radiology in assisting surgical and conservative management of placenta accreta with variable success. The main aim of this procedure is to reduce the risks of intraoperative haemorrhage during the caesarean delivery of pregnancies diagnosed antenatally with placenta accreta spectrum. Various combinations have been proposed, including intraoperative internal iliac artery and/or postoperative uterine artery embolization [202,203] and internal iliac artery [204–207] or abdominal balloon occlusion [208–212]. The latter technique has been increasingly used in China. However, the methodology of these studies is very heterogeneous with no data on the diagnosis of the different grades of villous invasion and variable confounding factors, such as placental position and number of previous caesarean deliveries. Small cohort studies have also been published on the use of a tourniquet [213,214] and of surgical artery ligation [215].	Evidence level 3
A single institution observational cohort study of 45 cases of placenta accreta describes the use of prophylactic lower abdominal aorta balloon occlusion and found a reduced need for blood transfusion [209]. One of the cases was complicated by lower extremity arterial thrombosis and another by ischaemic injury to the femoral nerve. A comparative study of abdominal aortic occlusion versus internal iliac artery occlusion found that aortic balloon occlusion resulted in better clinical outcomes with less blood loss, blood transfusion, balloon insertion time, fluoroscopy time and fetal radiation dose [212].	Evidence level 2-
A systematic review reported success rates of 159/177 (89.8%) for arterial embolisation, with secondary hysterectomy being necessary in 20/177 (11.3%) and subsequent menstruation occurring in 74/85 (87.1%). In 3/10 women (30%) a subsequent pregnancy occurred. Arterial balloon occlusion catheters have been associated with a success rate of 33/42 (78.6%) and the need for a secondary hysterectomy in 8/42 (19%) [181].	Evidence level 2++
The value of prophylactic placement of balloon catheters in the iliac arteries in cases of placenta accrete has been more controversial. This is mainly because of the higher risks of complications than embolisation, including iliac artery thrombus or rupture, and ischaemic nerve injury [216–219].	Evidence level 3
A small RCT of women presenting with a prenatal diagnosis of placenta accreta was published in 2015 [220]. The women were randomised to either preoperative prophylactic balloon catheters (n=13) or to a control group (n=14). No difference was observed for the number of women with blood loss greater than 2500 ml, number of plasma products transfused, duration of surgery, peripartum complications and hospitalisation length. Reversible adverse effects related to prophylactic balloon catheter insertion were noted in 2/13 (15.4%) cases.	Evidence level 1+

## 8.7. How are women with undiagnosed or unsuspected placenta accreta spectrum best managed at delivery?

If at the time of an elective repeat caesarean section, where both mother and baby are stable, it is immediately apparent that placenta percreta is present on opening the abdomen, the caesarean section should be delayed until the appropriate staff and resources have been assembled and adequate blood products are available. This may involve closure of the maternal abdomen and urgent transfer to a specialist unit for delivery. [New 2018]	✓
In case of unsuspected placenta accreta spectrum diagnosed after the birth of the baby, the placenta should be left in situ and an emergency hysterectomy performed. [New 2018]	D



If the placenta fails to separate with the usual measures, leaving it in place and closing, or leaving it in place, closing the uterus and proceeding to a hysterectomy are both associated with less blood loss than trying to separate it. Attempts at removing placenta accreta at caesarean section can lead to massive haemorrhage, high maternal morbidity and possible maternal death. These risks are particularly high when the caesarean section takes place in an environment with no emergency access to blood bank products and expertise in managing placenta accrete [20,21,122,135].

Evidence  
level 4

## 9. Clinical governance

### 9.1. Debriefing

Postnatal follow-up should include debriefing with an explanation of what happened, why it happened and any implications for future pregnancy or fertility. In particular, women where conservative treatment of placenta accrete spectrum has been successful should be informed of the risk of recurrence.

### 9.2. Training

Raising the awareness about the clinical risk factors of placenta accreta spectrum should be pursued locally, including organising policies or guidelines for flagging up women at risk and arranging for them to see a specialist consultant when suspected.

There should be appropriate training for ultrasound staff in the antenatal diagnosis of placenta accreta spectrum.

### 9.3. Clinical incident reporting

Any lack of compliance with the care bundle by the clinical team for a woman with either placenta praevia or accrete should be investigated.

There should be written protocols for the identification of and planning further care of women suspected to have placenta accreta spectrum.

## 10. Recommendations for future research

- A large prospective study comparing the impact on the management of the use of the 'low-lying placenta or placenta praevia' classification with the traditional classification grades of I–IV at different gestations is needed.
- Prospective studies are needed to assess the role of third trimester ultrasound in evaluating the risks of haemorrhage and emergency caesarean section in low-lying placenta and determining the mode of delivery.
- Large prospective population-based studies are needed to assess whether ultrasound is a cost-effective screening tool for placenta accreta spectrum in women with a history of caesarean section(s) presenting with a low-lying placenta or placenta praevia in the second trimester of pregnancy.
- Prospective comparative studies of ultrasound imaging, including transvaginal ultrasound and MRI, are needed to evaluate the diagnostic accuracy for evaluation of the depth and topography of villous invasion in adjacent organs.
- RCTs of optimal timing of delivery for both conditions (placenta praevia and placenta accreta) are needed.
- RCTs of surgical and nonsurgical management strategies for placenta accreta spectrum (including interventional radiology) and comparing conventional versus conservative management, stratified according to the depth and lateral extension of villous myometrial invasion, are needed.
- Future studies on the diagnosis and management of placenta accreta spectrum should use a standardised evidence-based approach, including systematic correlation between ultrasound signs and detailed clinical diagnosis at delivery, and pathologic confirmation of grades of villous invasiveness where possible.

## 11. Auditable topics

### 11.1. Placenta praevia

- Antenatal diagnosis of placenta praevia and low lying placenta (100%).
- Antenatal detection and treatment of anaemia (100%).
- Antenatal imaging performed according to hospital policy (100%).
- Appropriate antenatal delivery plan made and documented, to include discussion with a woman and her partner, documentation that the risks and indications for blood transfusion and hysterectomy have been discussed and that concerns, queries or refusals of treatments have been addressed (100%).
  - Involvement of local blood bank and haematologist in the care of women with placenta praevia and atypical antibodies (100%).
  - Appropriate personnel present at birth (100%).
  - Appropriate site for birth (100%).
  - Appropriate surgical approaches performed (100%).
  - Antenatal steroid administration between 34<sup>+0</sup> and 35<sup>+6</sup> weeks of gestation (100%).
  - Women requesting elective caesarean section for nonmedical reasons are informed of the risk of placenta praevia and accreta spectrum, and its consequences in future deliveries (100%).

### 11.2. Placenta accreta spectrum

- Antenatal imaging performed according to hospital policy with diagnosis confirmed at birth (100%).
- Appropriate antenatal delivery plan documented, to include discussions with women and their partners on the risks and indications of blood transfusion and hysterectomy, and having addressed any concerns (100%).
  - All elements of the care bundle satisfied before elective surgery in women with placenta accreta spectrum (100%):
    - consultant obstetrician planned and directly supervising the birth;
    - consultant anaesthetist planned and directly supervising anaesthetic at the birth;
    - blood and blood products available;
    - multidisciplinary involvement in preoperative planning;
    - discussion and consent includes possible interventions (such as hysterectomy, leaving the placenta in place, cell salvage and interventional radiology);
    - local availability of a level 2 critical care bed.

## 12. Useful links and support groups

- Royal College of Obstetricians and Gynaecologists. Low-lying placenta after 20 weeks (placenta praevia). Information for you. London: RCOG; 2018 [<https://www.rcog.org.uk/en/patients/patient-leaflets/a-low-lying-placenta-after-20-weeks-placenta-praevia/>].
- National Childbirth Trust. Placenta praevia – low-lying placenta [<https://www.nct.org.uk/pregnancy/low-lying-placenta/>].

## Appendix I

### Explanation of guidelines and evidence levels

Clinical guidelines are: ‘systematically developed statements which assist clinicians and patients in making decisions about appropriate treatment for specific conditions’. Each guideline is systematically developed using a standardised methodology. Exact details of this process can be found in Clinical Governance Advice No.1 Development of RCOG Green-top Guidelines (available on the RCOG website at <http://www.rcog.org.uk/green-top-development>). These recommendations are not intended to dictate an exclusive course of management or treatment. They must be evaluated with reference to individual patient needs, resources and limitations unique to the institution and variations in local populations. It is

hoped that this process of local ownership will help to incorporate these guidelines into routine practice. Attention is drawn to areas of clinical uncertainty where further research may be indicated.

The evidence used in this guideline was graded using the scheme below and the recommendations formulated in a similar fashion with a standardised grading scheme.

Classification of evidence levels		Grades of recommendation	
1++	High-quality meta-analyses, systematic reviews of randomised controlled trials (RCTs) or RCTs with a very low risk of bias	A	At least one meta-analysis, systematic reviews or RCT rated as 1++, and directly applicable to the target population; or a systematic review of RCTs or a body of evidence consisting principally of studies rated as 1+, directly applicable to the target population and demonstrating overall consistency of results
1+	Well-conducted meta-analyses, systematic reviews of RCTs or RCTs with a low risk of bias		
1–	Meta-analyses, systematic reviews of RCTs or RCTs with a high risk of bias	B	A body of evidence including studies rated as 2++ directly applicable to the target population, and demonstrating overall consistency of results; or Extrapolated evidence from studies rated as 1++ or 1+
2++	High-quality systematic reviews of case–control or cohort studies or high-quality case–control or cohort studies with a very low risk of confounding, bias or chance and a high probability that the relationship is causal	C	A body of evidence including studies rated as 2+ directly applicable to the target population, and demonstrating overall consistency of results; or Extrapolated evidence from studies rated as 2++
2+	Well-conducted case–control or cohort studies with a low risk of confounding, bias or chance and a moderate probability that the relationship is causal	D	Evidence level 3 or 4; or Extrapolated evidence from studies rated as 2+
2–	Case–control or cohort studies with a high risk of confounding, bias or chance and a significant risk that the relationship is not causal		
3	Non-analytical studies, e.g. case reports, case series	✓	<b>Good Practice Points</b> Recommended best practice based on the clinical experience of the guideline development group
4	Expert opinion		

## Appendix II

### Flow diagram for ultrasound diagnosis and follow-up of placenta praevia and placenta accreta spectrum



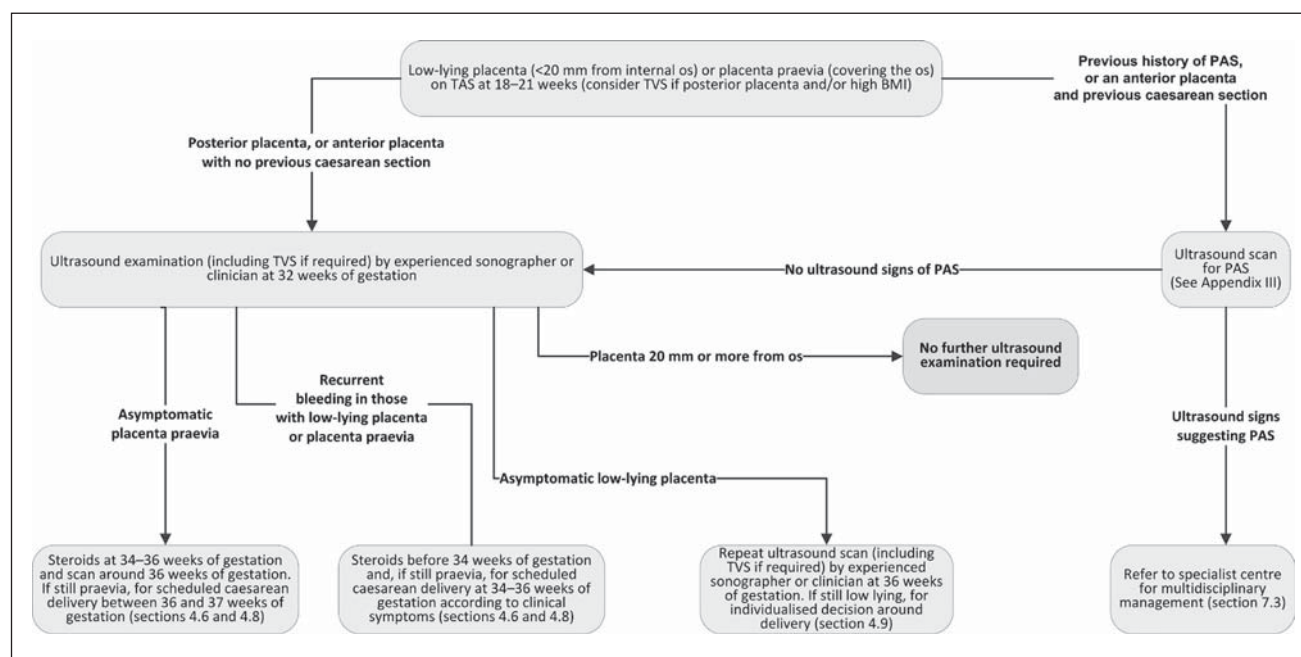

**Abbreviations:** BMI – body mass index; PAS – placenta accreta spectrum; TAS – transabdominal scan; TVS – transvaginal scan.

### Appendix III

#### Ultrasound imaging signs commonly used to diagnose placenta accreta spectrum (modified from Collins SL) [140]

Ultrasound imaging signs	Description
<b>2D greyscale signs</b>	
Loss of the 'clear zone'	Loss or irregularity of the hypoechoic plane in the myometrium underneath the placental bed (the 'clear zone').
Abnormal placental lacunae	Presence of numerous lacunae, including some that are large and irregular (Finberg grade 3), often containing turbulent flow visible in greyscale imaging.
Bladder wall interruption	Loss or interruption of the bright bladder wall (the hyperechoic band or 'line' between the uterine serosa and the bladder lumen).
Myometrial thinning	Thinning of the myometrium overlying the placenta to less than 1 mm or undetectable.
Placental bulge	Deviation of the uterine serosa away from the expected plane, caused by an abnormal bulge of placental tissue into a neighboring organ, typically the bladder. The uterine serosa appears intact but the outline shape is distorted.
Focal exophytic mass	Placental tissue seen breaking through the uterine serosa and extending beyond it. Most often seen inside a filled urinary bladder.
<b>2D colour Doppler signs</b>	
Uterovesical hypervascularity	Striking amount of colour Doppler signal seen between the myometrium and the posterior wall of the bladder. This sign probably indicates numerous, closely packed, tortuous vessels in that region (demonstrating multidirectional flow and aliasing artifact).
Subplacental hypervascularity	Striking amount of colour Doppler signal seen in the placental bed. This sign probably indicates numerous, closely packed, tortuous vessels in that region (demonstrating multidirectional flow and aliasing artifact).
Bridging vessels	Vessels appearing to extend from the placenta, across the myometrium and beyond the serosa into the bladder or other organs. Often running perpendicular to the myometrium.
Placental lacunae feeder vessels	Vessels with high velocity blood flow leading from the myometrium into the placental lacunae, causing turbulence upon entry.
<b>3D colour Doppler signs</b>	
Intraplacental hypervascularity (power Doppler)	Complex, irregular arrangement of numerous placental vessels, exhibiting tortuous courses and varying calibers.

## REFERENCES

- Jauniaux E, Jurkovic D. Placenta accreta: pathogenesis of a 20<sup>th</sup> century iatrogenic uterine disease. *Placenta* 2012; 33: 244–251.
- Solheim KN, Esakoff TF, Little SE, Cheng YW, Sparks TN, Caughey AB. The effect of cesarean delivery rates on the future incidence of placenta previa, placenta accreta, and maternal mortality. *J Matern Fetal Neonatal Med* 2011; 24: 1341–1346.
- Bowman ZS, Eller AG, Bardsley TR, Greene T, Varner MW, Silver RM. Risk factors for placenta accreta: a large prospective cohort. *Am J Perinatol* 2014; 31: 799–804.
- Vintzileos AM, Ananth CV, Smulian JC. Using ultrasound in the clinical management of placental implantation abnormalities. *Am J Obstet Gynecol* 2015; 213: S70–77.
- Silver RM. Abnormal placentation: Placenta previa, vasa previa and placenta accreta. *Obstet Gynecol* 2015; 126: 654–668.
- Jauniaux E, Campbell S. Ultrasonographic assessment of placental abnormalities. *Am J Obstet Gynecol* 1990; 163: 1650–1658.
- Ballas S, Gitstein S, Jaffa AJ, Peyser MR. Midtrimester placenta previa: normal or pathologic finding. *Obstet Gynecol* 1979; 54: 12–14.
- Reddy UM, Abuhamad AZ, Levine D, Saade GR; Fetal Imaging Workshop Invited Participants. Fetal imaging: Executive summary of a joint Eunice Kennedy Shriver National Institute of Child Health and Human Development, Society for Maternal-Fetal Medicine, American Institute of Ultrasound in Medicine, American College of Obstetricians and Gynecologists, American College of Radiology, Society for Pediatric Radiology, and Society of Radiologists in Ultrasound Fetal Imaging Workshop. *J Ultrasound Med* 2014; 33: 745–757.
- Vahanian SA, Lavery JA, Ananth CV, Vintzileos A. Placental implantation abnormalities and risk of preterm delivery: a systematic review and metaanalysis. *Am J Obstet Gynecol* 2015; 213: S78–90.
- Ruiter L, Eschbach SJ, Burgers M, Rengerink KO, van Pampus MG, Goes BY, et al. Predictors for emergency cesarean delivery in women with placenta previa. *Am J Perinatol* 2016; 33: 1407–1414.
- Irving C, Hertig AT. A study of placenta accreta. *Surg Gynec Obst* 1937; 64: 178–200.
- Luke RK, Sharpe JW, Greene RR. Placenta accreta: the adherent or invasive placenta. *Am J Obstet Gynecol* 1966; 95: 660–668.
- Fox H, Sebire NJ, editors. Pathology of the Placenta. 3rd edition. Philadelphia: Saunders-Elsevier; 2007.
- Benirschke K, Burton GJ, Baergen RN, editors. Pathology of the Human Placenta. 6th ed. Berlin: Springer-Verlag; 2012.
- Zosmer N, Jauniaux E, Bunce C, Panaiotova J, Shaikh H, Nicholaides KH. Interobserver agreement on standardized ultrasound and histopathologic signs for the prenatal diagnosis of placenta accreta spectrum disorders. *Int J Gynaecol Obstet* 2018; 140: 326–331.
- Jauniaux E, Collins SL, Jurkovic D, Burton GJ. Accreta placentation: a systematic review of prenatal ultrasound imaging and grading of villous invasiveness. *Am J Obstet Gynecol* 2016; 215: 712–721.
- Jauniaux E, Collins S, Burton GJ. Placenta accreta spectrum: pathophysiology and evidence-based anatomy for prenatal ultrasound imaging. *Am J Obstet Gynecol* 2018; 218: 75–87.
- Collins SL, Chantraine F, Morgan TK, Jauniaux E. Abnormally adherent and invasive placenta: a spectrum disorder in need of a name. *Ultrasound Obstet Gynecol* 2018; 51: 165–166.
- O'Brien JM, Barton JR, Donaldson ES. The management of placenta percreta: conservative and operative strategies. *Am J Obstet Gynecol* 1996; 175: 1632–1638.
- Bowman ZS, Manuck TA, Eller AG, Simons M, Silver RM. Risk factors for unscheduled delivery in patients with placenta accreta. *Am J Obstet Gynecol* 2014; 210: 241.e1–6.
- Shamshirsaz AA, Fox KA, Salமான B, Diaz-Arastia CR, Lee W, Baker BW, et al. Maternal morbidity in patients with morbidly adherent placenta treated with and without a standardized multidisciplinary approach. *Am J Obstet Gynecol* 2015; 212: 218.e1–9.
- Shamshirsaz AA, Fox KA, Erfani H, Clark SL, Salமான B, Baker BW, et al. Multidisciplinary team learning in the management of the morbidly adherent placenta: outcome improvements over time. *Am J Obstet Gynecol* 2017; 216: 612.e1–e5.
- Ananth CV, Smulian JC, Vintzileos AM. The association of placenta previa with history of cesarean delivery and abortion: a meta-analysis. *Am J Obstet Gynecol* 1997; 177: 1071–1078.
- Marshall NE, Fu R, Guise JM. Impact of multiple cesarean deliveries on maternal morbidity: a systematic review. *Am J Obstet Gynecol* 2011; 205: 262.e1–8.
- Klar M, Michels KB. Cesarean section and placental disorders in subsequent pregnancies — a meta-analysis. *J Perinat Med* 2014; 42: 571–583.
- Getahun D, Oyelese Y, Salihu HM, Ananth CV. Previous cesarean delivery and risks of placenta previa and placental abruption. *Obstet Gynecol* 2006; 107: 771–778.
- Downes KL, Hinkle SN, Sjaarda LA, Albert PS, Grantz KL. Previous prelabor or intrapartum cesarean delivery and risk of placenta previa. *Am J Obstet Gynecol* 2015; 212: 669.e1–6.
- Ananth CV, Demissie K, Smulian JC, Vintzileos AM. Placenta praevia in singleton and twin births in the United States, 1989 through 1998: a comparison of risk factor profiles and associated conditions. *Am J Obstet Gynecol* 2003; 188: 275–281.
- Weis MA, Harper LM, Roehl KA, Odibo AO, Cahill AG. Natural history of placenta previa in twins. *Obstet Gynecol* 2012; 120: 753–758.
- Grady R, Alavi N, Vale R, Khandwala M, McDonald SD. Elective single embryo transfer and perinatal outcomes: a systematic review and meta-analysis. *Fertil Steril* 2012; 97: 324–331.
- Korosec S, Ban Frangez H, Verdenik I, Kladnik U, Kotar V, Virant-Klun I, et al. Singleton pregnancy outcomes after in vitro fertilization with fresh or frozen-thawed embryo transfer and incidence of placenta praevia. *Biomed Res Int* 2014; 2014: 431797.
- Qin J, Liu X, Sheng X, Wang H, Gao S. Assisted reproductive technology and the risk of pregnancy-related complications and adverse pregnancy outcomes in singleton pregnancies: a metaanalysis of cohort studies. *Fertil Steril* 2016; 105: 73–85.e1–6.
- Karami M, Jenabi E, Fereidooni B. The association of placenta previa and associated reproductive techniques: a meta-analysis. *J Matern Fetal Neonatal Med* 2017; 284: 47–51.
- Shobeiri F, Jenabi E. Smoking and placenta previa: a meta-analysis. *J Matern Fetal Neonatal Med* 2017; 30: 2985–2990.
- Rosenberg T, Pariente G, Sergienko R, Wiznitzer A, Sheiner E. Critical analysis of risk factors and outcome of placenta previa. *Arch Gynecol Obstet* 2011; 284: 47–51.
- National Institute of Health and Care Excellence. Antenatal Care for Uncomplicated Pregnancies. Clinical Guideline 62. Manchester: NICE; 2017.
- UK National Screening Committee. Screening for Vasa Praevia in the Second Trimester of Pregnancy. External Review Against Programme Appraisal Criteria for the UK National Screening Committee (UK NSC). London: UK NSC; 2017.
- Dashe JS, McIntire DD, Ramus RM, Santos-Ramos R, Twickler DM. Persistence of placenta previa according to gestational age at ultrasound detection. *Obstet Gynecol* 2002; 99: 692–697.
- Cho JY, Lee YH, Moon MH, Lee JH. Difference in migration of placenta according to the location and type of placenta previa. *J Clin Ultrasound* 2008; 36: 79–84.



40. Eichelberger KY, Haeri S, Kessler DC, Swartz A, Herring A, Wolfe HM. Placenta previa in the second trimester: sonographic and clinical factors associated with its resolution. *Am J Perinatol* 2011; 28: 735–739.
41. Copland JA, Craw SM, Herbison P. Low-lying placenta: who should be recalled for a follow-up scan? *J Med Imaging Radiat Oncol* 2012; 56: 158–162.
42. Robinson AJ, Muller PR, Allan R, Ross R, Baghurst PA, Keirse MJ. Precise mid-trimester placenta localisation: does it predict adverse outcomes? *Aust N Z J Obstet Gynaecol* 2012; 52: 156–160.
43. Lal AK, Nyholm J, Wax J, Rose CH, Watson WJ. Resolution of complete placenta previa: does prior cesarean delivery matter? *J Ultrasound Med* 2012; 31: 577–580.
44. Kapoor S, Thomas JT, Petersen SG, Gardener GJ. Is the third trimester repeat ultrasound scan for placental localisation needed if the placenta is low lying but clear of the os at the midtrimester morphology scan? *Aust N Z J Obstet Gynaecol* 2014; 54: 428–432.
45. Quant HS, Friedman AM, Wang E, Parry S, Schwartz N. Transabdominal ultrasonography as a screening test for second trimester placenta previa. *Obstet Gynecol* 2014; 123: 628–633.
46. Heller HT, Mullen KM, Gordon RW, Reiss RE, Benson CB. Outcomes of pregnancies with a low-lying placenta diagnosed on second-trimester sonography. *J Ultrasound Med* 2014; 33: 691–696.
47. Kohari KS, Roman AS, Fox NS, Feinberg J, Saltzman DH, Klauser CK, et al. Persistence of placenta previa in twin gestations based on gestational age at sonographic detection. *J Ultrasound Med* 2012; 31: 985–989.
48. Sherman SJ, Carlson DE, Platt LD, Medearis AL. Transvaginal ultrasound: does it help in the diagnosis of placenta previa? *Ultrasound Obstet Gynecol* 1992; 2: 256–260.
49. Mustaf\_a SA, Brizot ML, Carvalho MH, Watanabe L, Kahhale S, Zugaib M. Transvaginal ultrasonography in predicting placenta previa at delivery: a longitudinal study. *Ultrasound Obstet Gynecol* 2002; 20: 356–359.
50. Becker RH, Vonk R, Mende BC, Ragosch V, Entezami M. The relevance of placental location at 20–23 gestational weeks for prediction of placenta previa at delivery: evaluation of 8650 cases. *Ultrasound Obstet Gynecol* 2001; 17: 496–501.
51. Oppenheimer L, Holmes P, Simpson N, Dabrowski A. Diagnosis of low-lying placenta: can migration in the third trimester predict outcome? *Ultrasound Obstet Gynecol* 2001; 18: 100–102.
52. Taipale P, Hiilesmaa V, Ylöstalo P. Transvaginal ultrasonography at 18–23 weeks in predicting placenta praevia at delivery. *Ultrasound Obstet Gynecol* 1998; 12: 422–425.
53. Lauria MR, Smith RS, Treadwell MC, Comstock CH, Kirk JS, Lee W, et al. The use of second-trimester transvaginal sonography to predict placenta previa. *Ultrasound Obstet Gynecol* 1996; 8: 337–340.
54. Smith RS, Lauria MR, Comstock CH, Treadwell MC, Kirk JS, Lee W, et al. Transvaginal ultrasonography for all placentas that appear to be low-lying or over the internal cervical os. *Ultrasound Obstet Gynecol* 1997; 9: 22–24.
55. Leerentveld RA, Gilberts EC, Arnold MJ, Wladimiroff JW. Accuracy and safety of transvaginal sonographic placental localization. *Obstet Gynecol* 1990; 76: 759–762.
56. Conde-Agudelo A, Romero R. Predictive accuracy of changes in transvaginal sonographic cervical length over time for preterm birth: a systematic review and metaanalysis. *Am J Obstet Gynecol* 2015; 213: 789–801.
57. Ghi T, Contro E, Martina T, Piva M, Morandi R, Orsini LF, et al. Cervical length and risk of antepartum bleeding in women with complete placenta previa. *Ultrasound Obstet Gynecol* 2009; 33: 209–212.
58. Zaitoun MM, El Behery MM, Abd El Hameed AA, Soliman BS. Does cervical length and the lower placental edge thickness measurement correlates with clinical outcome in cases of complete placenta previa? *Arch Gynecol Obstet* 2011; 284: 867–873.
59. Mimura T, Hasegawa J, Nakamura M, Matsuoka R, Ichizuka K, Sekizawa A, et al. Correlation between the cervical length and the amount of bleeding during cesarean section in placenta previa. *J Obstet Gynaecol Res* 2011; 37: 830–835.
60. Sekiguchi A, Nakai A, Okuda N, Inde Y, Takeshita T. Consecutive cervical length measurements as a predictor of preterm cesarean section in complete placenta previa. *J Clin Ultrasound* 2015; 43: 17–22.
61. Neilson JP. Interventions for suspected placenta praevia. *Cochrane Database Syst Rev* 2003; (2): CD001998.
62. Wing DA, Paul RH, Millar LK. Management of the symptomatic placenta previa: a randomized, controlled trial of inpatient versus outpatient expectant management. *Am J Obstet Gynecol* 1996; 175: 806–811.
63. Pivano A, Alessandrini M, Desbriere R, Agostini A, Opinel P, d'Ercole C, et al. A score to predict the risk of emergency caesarean delivery in women with antepartum bleeding and placenta praevia. *Eur J Obstet Gynecol Reprod Biol* 2015; 195: 173–176.
64. Lal AK, Hibbard JU. Placenta previa: an outcome-based cohort study in a contemporary obstetric population. *Arch Gynecol Obstet* 2015; 292: 299–305.
65. Nørgaard LN, Pinborg A, Lidegaard Ø, Bergholt T. A Danish national cohort study on neonatal outcome in singleton pregnancies with placenta previa. *Acta Obstet Gynecol Scand* 2012; 91: 546–551.
66. Roberts D, Brown J, Medley N, Dalziel SR. Antenatal corticosteroids for accelerating fetal lung maturation for women at risk of preterm birth. *Cochrane Database Syst Rev* 2017; 3: CD004454.
67. Gyamfi-Bannerman C, Thom EA, Blackwell SC, Tita AT, Reddy UM, Saade GR, et al.; NICHD Maternal–Fetal Medicine Units Network. Antenatal betamethasone for women at risk for late preterm delivery. *N Engl J Med* 2016; 374: 1311–1320.
68. Zlatnik MG, Little SE, Kohli P, Kaimal AJ, Stotland NE, Caughey AB. When should women with placenta previa be delivered? A decision analysis. *J Reprod Med* 2010; 55: 373–381.
69. Bose DA, Assel BG, Hill JB, Chauhan SP. Maintenance tocolytics for preterm symptomatic placenta previa: a review. *Am J Perinatol* 2011; 28: 45–50.
70. Verspyck E, de Vienne C, Muszynski C, Bubenheim M, Chanavaz–Lacheray I, Dreyfus M, et al. Maintenance nifedipine therapy for preterm symptomatic placenta previa: A randomized, multicenter, double-blind, placebo-controlled trial. *PLoS One* 2017; 23: e0173717.
71. American College of Obstetricians and Gynaecologists. ACOG committee opinion no. 560: Medically indicated late-preterm and early-term deliveries. *Obstet Gynecol* 2013; 121: 908–910.
72. Spong CY, Mercer BM, D'alton M, Kilpatrick S, Blackwell S, Saade G. Timing of indicated late-preterm and early-term birth. *Obstet Gynecol* 2011; 118: 323–333.
73. Zlatnik MG, Cheng YW, Norton ME, Thiet MP, Caughey AB. Placenta previa and the risk of preterm delivery. *J Matern Fetal Neonatal Med* 2007; 20: 719–723.
74. Balayla J, Wo BL, Bédard MJ. A late-preterm, early-term stratified analysis of neonatal outcomes by gestational age in placenta previa: defining the optimal timing for delivery. *J Matern Fetal Neonatal Med* 2015; 28: 1756–1761.
75. Bhide A, Prefumo F, Moore J, Hollis B, Thilaganathan B. Placental edge to internal os distance in the late third trimester and mode of delivery in placenta praevia. *BJOG* 2003; 110: 860–864.
76. Ghourab S. Third-trimester transvaginal ultrasonography in placenta previa: does the shape of the lower placental edge predict clinical outcome? *Ultrasound Obstet Gynecol* 2001; 18: 103–108.
77. Saitoh M, Ishihara K, Sekiya T, Araki T. Anticipation of uterine bleeding in placenta previa based on vaginal sonographic evaluation. *Gynecol Obstet Invest* 2002; 54: 37–42.
78. Taga A, Sato Y, Sakae C, Satake Y, Emoto I, Maruyama S, et al. Planned vaginal delivery versus planned cesarean delivery in cases of low-lying placenta. *J Matern Fetal Neonatal Med* 2017; 30: 618–622.

79. Vergani P, Ornaghi S, Pozzi I, Beretta P, Russo FM, Follesa I, et al. Placenta previa: distance to internal os and mode of delivery. *Am J Obstet Gynecol* 2009; 201: 266.e1–5.
80. Nakamura M, Hasegawa J, Matsuoka R, Mimura T, Ichizuka K, Sekizawa A, et al. Amount of hemorrhage during vaginal delivery correlates with length from placental edge to external os in cases with low-lying placenta whose length between placental edge and internal os was 1–2 cm. *J Obstet Gynaecol Res* 2012; 38: 1041–1045.
81. Al Wadi K, Schneider C, Bury C, Reid G, Hunt J, Menticoglou S. Evaluating the safety of labour in women with a placental edge 11 to 20 mm from the internal cervical Os. *J Obstet Gynaecol Can* 2014; 36: 674–677.
82. Wortman AC, Twickler DM, McIntire DD, Dashe JS. Bleeding complications in pregnancies with low-lying placenta. *J Matern Fetal Neonatal Med* 2016; 29: 1367–1371.
83. Royal College of Obstetricians and Gynaecologists. Caesarean Section. Consent Advice No. 7. London: RCOG; 2009.
84. Thomas J, Paranjthy S, editors. The National Sentinel Caesarean Section Audit Report. London: RCOG Press; 2001.
85. Baba Y, Matsubara S, Ohkuchi A, Usui R, Kuwata T, Suzuki H, et al. Anterior placentation as a risk factor for massive hemorrhage during cesarean section in patients with placenta previa. *J Obstet Gynaecol Res* 2014; 40: 1243–1248.
86. Gibbins KJ, Einerson BD, Varner MW, Silver RM. Placenta previa and maternal haemorrhagic morbidity. *J Matern Fetal Neonatal Med* 2018; 31: 494–499.
87. Mavrides E, Allard S, Chandraran E, Collins P, Green L, Hunt BJ, et al. on behalf of the Royal College of Obstetricians and Gynaecologists. Prevention and management of postpartum haemorrhage. *BJOG* 2016; 124: e106–149.
88. Royal College of Obstetricians and Gynaecologists. Blood Transfusions in Obstetrics. Green-top Guideline No. 47. London: RCOG; 2015.
89. Madsen K, Grønbeck L, Riffbjerg Larsen C, Østergaard J, Bergholt T, Langhoff-Roos J, et al. Educational strategies in performing cesarean section. *Acta Obstet Gynecol Scand* 2013; 92: 256–263.
90. Pelosi MA, Apuzzo J, Frichione D, Gowda VV. The “intraabdominal version technique” for delivery of transverse lie by lowsegment cesarean section. *Am J Obstet Gynecol* 1979; 135: 1009–1011.
91. Hong JY, Jee YS, Yoon HJ, Kim SM. Comparison of general and epidural anesthesia in elective cesarean section for placenta previa totalis: maternal hemodynamics, blood loss and neonatal outcome. *Int J Obstet Anesth* 2003; 12: 12–16.
92. Butwick AJ, Carvalho B, El-Sayed YY. Risk factors for obstetric morbidity in patients with uterine atony undergoing cesarean delivery. *Br J Anaesth* 2014; 113: 661–668.
93. Goucher H, Wong CA, Patel SK, Toledo P. Cell salvage in obstetrics. *Anesth Analg* 2015; 121: 465–468.
94. Morikawa M, Kuramoto A, Nakayama M, Oguchi H, Hasegawa M, Funakoshi T, et al. Intraoperative red cell salvage during obstetric surgery in 50 Japanese women. *Int J Gynaecol Obstet* 2015; 128: 256–259.
95. Verspyck E, Douysset X, Roman H, Marret S, Marpeau L. Transecting versus avoiding incision of the anterior placenta previa during cesarean delivery. *Int J Gynaecol Obstet* 2015; 128: 44–47.
96. Zou L, Zhong S, Zhao Y, Zhu J, Chen L. Evaluation of “J”-shaped uterine incision during cesarean section in patients with placenta previa: a retrospective study. *J Huazhong Univ Sci Technolog Med Sci* 2010; 30: 212–216.
97. Kumru P, Demirci O, Erdogdu E, Arsoy R, Ertekin AA, Tugrul S, et al. The Bakri balloon for the management of postpartum hemorrhage in cases with placenta previa. *Eur J Obstet Gynecol Reprod Biol* 2013; 167: 167–170.
98. Beckmann MM, Chaplin J. Bakri balloon during cesarean delivery for placenta previa. *Int J Gynaecol Obstet* 2014; 124: 118–122.
99. Cho HY, Park YW, Kim YH, Jung I, Kwon JY. Efficacy of intrauterine Bakri balloon tamponade in cesarean section for placenta previa patients. *PLoS One* 2015; 10: e0134282.
100. Maher MA, Abdelaziz A. Comparison between two management protocols for postpartum hemorrhage during cesarean section in placenta previa: Balloon protocol versus non-balloon protocol. *J Obstet Gynaecol Res* 2017; 43: 447–455.
101. Soyama H, Miyamoto M, Sasa H, Ishibashi H, Yoshida M, Nakatsuka M, et al. Effect of routine rapid insertion of Bakri balloon tamponade on reducing hemorrhage from placenta previa during and after cesarean section. *Arch Gynecol Obstet* 2017; 296: 469–474.
102. Uygur D, Altun Ensari T, Ozgu–Erdinc AS, Dede H, Erkaya S, Danisman AN. Successful use of BT-Cath(®) balloon tamponade in the management of postpartum haemorrhage due to placenta previa. *Eur J Obstet Gynecol Reprod Biol* 2014; 181: 223–228.
103. Ishii T, Sawada K, Koyama S, Isobe A, Wakabayashi A, Takiuchi T, et al. Balloon tamponade during cesarean section is useful for severe post-partum hemorrhage due to placenta previa. *J Obstet Gynaecol Res* 2012; 38: 102–107.
104. B-Lynch C, Coker A, Lawal AH, Abu J, Cowen MJ. The B-Lynch surgical technique for the control of massive postpartum haemorrhage: an alternative to hysterectomy? Five cases reported. *Br J Obstet Gynaecol* 1997; 104: 372–375.
105. Yoong W, Ridout A, Memtsa M, Stavroulis A, Aref-Adib M, Ramsay-Marcelle Z, et al. Application of uterine compression suture in association with intrauterine balloon tamponade (‘uterine sandwich’) for postpartum hemorrhage. *Acta Obstet Gynecol Scand* 2012; 91: 147–151.
106. Inoue S, Masuyama H, Hiramatsu Y; Multi-Institutional Study Group of Transarterial Embolization for Massive Obstetric Haemorrhage in Chugoku & Shikoku Area Society of Obstetrics and Gynecology. Efficacy of transarterial embolisation in the management of post-partum haemorrhage and its impact on subsequent pregnancies. *Aust N Z J Obstet Gynaecol* 2014; 54: 541–545.
107. Broekman EA, VersteegH, Vos LD, Dijksterhuis MG, Papatsonis DN. Temporary balloon occlusion of the internal iliac arteries to prevent massive hemorrhage during cesarean delivery among patients with placenta previa. *Int J Gynaecol Obstet* 2015; 128: 118–121.
108. Sentilhes L, Gromez A, Clavier E, Resch B, Verspyck E, Marpeau L. Fertility and pregnancy following pelvic arterial embolisation for postpartum haemorrhage. *BJOG* 2010; 117: 84–93.
109. Doumouchtsis SK, Nikolopoulos K, Talaulikar V, Krishna A, Arulkumaran S. Menstrual and fertility outcomes following the surgical management of postpartum haemorrhage: a systematic review. *BJOG* 2014; 121: 382–388.
110. Soro MP, Denys A, de Rham M, Baud D. Short and long term adverse outcomes after arterial embolisation for the treatment of postpartum haemorrhage: a systematic review. *Eur Radiol* 2017; 27: 749–762.
111. Wu S, Kocherginsky M, Hibbard JU. Abnormal placentation: twenty-year analysis. *Am J Obstet Gynecol* 2005; 192: 1458–1461.
112. Silver RM, Landon MB, Rouse DJ, Leveno KJ, Spong CY, Thom EA, et al.; National Institute of Child Health and Human Development Maternal-Fetal Medicine Units Network. Maternal morbidity associated with multiple repeat cesarean deliveries. *Obstet Gynecol* 2006; 107: 1226–1232.
113. Fitzpatrick KE, Sellers S, Spark P, Kurinczuk JJ, Brocklehurst P, Knight M. Incidence and risk factors for placenta accreta/increta/percreta in the UK: a national case-control study. *PLoS One* 2012; 7: e52893.
114. Morlando M, Sarno L, Napolitano R, Capone A, Tessitore G, Maruotti GM, et al. Placenta accreta: incidence and risk factors in an area with a particularly high rate of cesarean section. *Acta Obstet Gynecol Scand* 2013; 92: 457–460.
115. Cook JR, Jarvis S, Knight M, Dhanjal MK. Multiple repeat cesarean section in the UK: incidence and consequences to mother and child. A national, prospective, cohort study. *BJOG* 2013; 120: 85–91.
116. Higgins MF, Monteith C, Foley M, O’Herlihy C. Real increasing incidence of hysterectomy for placenta accreta following previous cesarean section. *Eur J Obstet Gynecol Reprod Biol* 2013; 171: 54–56.

117. Eshkoli T, Weintraub AY, Sergienko R, Sheiner E. Placenta accreta: risk factors, perinatal outcomes, and consequences for subsequent births. *Am J Obstet Gynecol* 2013; 208: 219.e1–7.
118. Kamara M, Henderson JJ, Doherty DA, Dickinson JE, Pennell CE. The risk of placenta accreta following primary elective caesarean delivery: a case-control study. *BJOG* 2013; 120: 879–886.
119. Creanga AA, Bateman BT, Butwick AJ, Raleigh L, Maeda A, Kuklina E, et al. Morbidity associated with cesarean delivery in the United States: is placenta accreta an increasingly important contributor? *Am J Obstet Gynecol* 2015; 213: 384.e1–11.
120. Thurn L, Lindqvist PG, Jakobsson M, Colmorn LB, Klungsoyr K, Bjarnadóttir RI, et al. Abnormally invasive placenta-prevalence, risk factors and antenatal suspicion: results from a large population-based pregnancy cohort study in the Nordic countries. *BJOG* 2016; 123: 1348–1355.
121. Farquhar CM, Li Z, Lensen S, McLintock C, Pollock W, Peek MJ, et al. Incidence, risk factors and perinatal outcomes for placenta accreta in Australia and New Zealand: a casecontrol study. *BMJ Open* 2017; 7: e017713.
122. Balayla J, Bondarenko HD. Placenta accreta and the risk of adverse maternal and neonatal outcomes. *J Perinat Med* 2013; 41: 141–149.
123. Esh–Broder E, Ariel I, Abas–Bashir N, Bdoelch Y, Celnikier DH. Placenta accreta is associated with IVF pregnancies: a retrospective chart review. *BJOG* 2011; 118: 1084–1089.
124. Ishihara O, Araki R, Kuwahara A, Itakura A, Saito H, Adamson GD. Impact of frozen-thawed single-blastocyst transfer on maternal and neonatal outcome: an analysis of 277,042 single-embryo transfer cycles from 2008 to 2010 in Japan. *Fertil Steril* 2014; 101: 128–133.
125. Kaser DJ, Melamed A, Bormann CL, Myers DE, Missmer SA, Walsh BW, et al. Cryopreserved embryo transfer is an independent risk factor for placenta accreta. *Fertil Steril* 2015; 103: 1176–1184.e2.
126. Ben Nagi J, Ofili–Yebovi D, Marsh M, Jurkovic D. First-trimester cesarean scar pregnancy evolving into placenta previa/accreta at term. *J Ultrasound Med* 2005; 24: 1569–1573.
127. Zosmer N, Fuller J, Shaikh H, Johns J, Ross JA. Natural history of early first-trimester pregnancies implanted in Cesarean scars. *Ultrasound Obstet Gynecol* 2015; 46: 367–375.
128. Timor–Tritsch IE, Monteagudo A, Cali G, Palacios–Jaraquemada JM, Maymon R, Arslan AA, et al. Cesarean scar pregnancy and early placenta accreta share common histology. *Ultrasound Obstet Gynecol* 2014; 43: 383–395.
129. Jurkovic D, Knez J, Appiah A, Farahani L, Mavrelis D, Ross JA. Surgical treatment of Cesarean scar pregnancy: efficacy and safety of ultrasound-guided suction curettage. *Ultrasound Obstet Gynecol* 2016; 47: 511–517.
130. Cali G, Forlani F, Timor–Tritsch IE, Palacios–Jaraquemada J, Minneci G, D'Antonio F. Natural history of Cesarean scar pregnancy on prenatal ultrasound: the crossover sign. *Ultrasound Obstet Gynecol* 2017; 50: 100–104.
131. Wright JD, Pri–Paz S, Herzog TJ, Shah M, Bonanno C, Lewin SN, et al. Predictors of massive blood loss in women with placenta accreta. *Am J Obstet Gynecol* 2011; 205: 38.e1–6.
132. Tikkanen M, Paavonen J, Loukovaara M, Stefanovic V. Antenatal diagnosis of placenta accreta leads to reduced blood loss. *Acta Obstet Gynecol Scand* 2011; 90: 1140–1146.
133. Chantaine F, Braun T, Gonser M, Henrich W, Tutschek B. Prenatal diagnosis of abnormally invasive placenta reduces maternal peripartum hemorrhage and morbidity. *Acta Obstet Gynecol Scand* 2013; 92: 439–444.
134. Hall T, Wax JR, Lucas FL, Cartin A, Jones M, Pinette MG. Prenatal sonographic diagnosis of placenta accreta: Impact on maternal and neonatal outcomes. *J Clin Ultrasound* 2014; 42: 449–455.
135. Silver RM, Fox KA, Barton JR, Abuhamad AZ, Simhan H, Huls CK, et al. Center of excellence for placenta accreta. *Am J Obstet Gynecol* 2015; 212: 561–568.
136. Bailit JL, Grobman WA, Rice MM, Reddy UM, Wapner RJ, Varner MW, et al.; Eunice Kennedy Shriver National Institute of Child Health and Human Development (NICHD) Maternal–Fetal Medicine Units (MFMU) Network. Morbidly adherent placenta treatments and outcomes. *Obstet Gynecol* 2015; 125: 683–689.
137. Bowman ZS, Eller AG, Kennedy AM, Richards DS, Winter TC 3rd, Woodward PJ, et al. Accuracy of ultrasound for the prediction of placenta accreta. *Am J Obstet Gynecol* 2014; 211: 177.e1–7.
138. Smulian JC, Pascual AL, Hesham H, Qureshey E, Bijoy Thomas M, Depuy AM, et al. Invasive placental disease: the impact of a multidisciplinary team approach to management. *J Matern Fetal Neonatal Med* 2017; 30: 1423–1427.
139. Cal JG, Giambanco L, Puccio G, Forlani F. Morbidly adherent placenta: evaluation of ultrasound diagnostic criteria and differentiation of placenta accreta from percreta. *Ultrasound Obstet Gynecol* 2013; 41: 406–412.
140. Collins SL, Ashcroft A, Braun T, Calda P, Langhoff–Ross J, Morel O, et al.; European Working Group on Abnormally Invasive Placenta (EW–AIP). Proposal for standardized ultrasound descriptors of abnormally invasive placenta (AIP). *Ultrasound Obstet Gynecol* 2016; 47: 271–275.
141. Alfirevic Z, Tang AW, Collins SL, Robson SC, Palacios–Jaraquemada J; Ad–hoc International AIP Expert Group. Pro forma for ultrasound reporting in suspected abnormally invasive placenta (AIP): an international consensus. *Ultrasound Obstet Gynecol* 2016; 47: 276–278.
142. D'Antonio F, Iacovella C, Bhide A. Prenatal identification of invasive placentation using ultrasound: systematic review and meta-analysis. *Ultrasound Obstet Gynecol* 2013; 42: 509–517.
143. Jauniaux E, Bhide A. Prenatal ultrasound diagnosis and outcome of placenta previa accreta after cesarean delivery: a systematic review and meta-analysis. *Am J Obstet Gynecol* 2017; 217: 27–36.
144. Chantaine F, Nisolle M, Petit P, Schaaps JP, Foidart JM. Individual decisions in placenta increta and percreta: a case series. *J Perinat Med* 2012; 40: 265–270.
145. Palacios–Jaraquemada JM, Bruno CH, Martín E. MRI in the diagnosis and surgical management of abnormal placentation. *Acta Obstet Gynecol Scand* 2013; 92: 392–397.
146. Rahaim NS, Whitby EH. The MRI features of placental adhesion disorder and their diagnostic significance: systematic review. *Clin Radiol* 2015; 70: 917–925.
147. Meng X, Xie L, Song W. Comparing the diagnostic value of ultrasound and magnetic resonance imaging for placenta accreta: a systematic review and meta-analysis. *Ultrasound Med Biol* 2013; 39: 1958–1965.
148. D'Antonio F, Iacovella C, Palacios–Jaraquemada J, Bruno CH, Manzoli L, Bhide A. Prenatal identification of invasive placentation using magnetic resonance imaging: systematic review and meta-analysis. *Ultrasound Obstet Gynecol* 2014; 44: 8–16.
149. Millischer AE, Salomon LJ, Porcher R, Brasseur–Daudry M, Gourdier AL, Hornoy P, et al. Magnetic resonance imaging for abnormally invasive placenta: the added value of intravenous gadolinium injection. *BJOG* 2017; 124: 88–95.
150. Hornemann A, Bohlmann MK, Diedrich K, Kavallaris A, Kehl S, Kelling K, et al. Spontaneous uterine rupture at the 21st week of gestation caused by placenta percreta. *Arch Gynecol Obstet* 2011; 284: 875–878.
151. Dew L, Harris S, Yost N, Magee K, dePrisco G. Second trimester placenta percreta presenting as acute abdomen. *Proc (Bayl Univ Med Cent)* 2015; 28: 38–40.
152. Sun JN, Zhang BL, Yu HY, Zhang Q. Spontaneous uterine rupture due to placenta percreta during pregnancy. *Am J Emerg Med* 2016; 34: 1918.e1–3.



153. Abbas F, Talati J, Wasti S, Akram S, Ghaffar S, Qureshi R. Placenta percreta with bladder invasion as a cause of life threatening hemorrhage. *J Urol* 2000; 164: 1270–1274.
154. Wagaskar VG, Daga SO, Patwardhan SK. Placenta percreta presenting with delayed haematuria. *J Clin Diagn Res* 2015; 9: PD01–2.
155. Brown JV 3rd, Epstein HD, Laflamme LA, Goldstein BH. First-trimester placenta percreta with urinary bladder invasion. *Int J Gynaecol Obstet* 2016; 132: 102–103.
156. Vinograd A, Wainstock T, Mazor M, Beer-Weisel R, Klaitman V, Dukler D, et al. Placenta accreta is an independent risk factor for late pre-term birth and perinatal mortality. *J Matern Fetal Neonatal Med* 2015; 28: 1381–1387.
157. Mehrabadi A, Hutcheon JA, Liu S, Bartholomew S, Kramer MS, Liston RM, et al.; Maternal Health Study Group of Canadian Perinatal Surveillance System (Public Health Agency of Canada). Contribution of placenta accreta to the incidence of postpartum hemorrhage and severe postpartum hemorrhage. *Obstet Gynecol* 2015; 125: 814–821.
158. Jolley JA, Nageotte MP, Wing DA, Shrivastava VK. Management of placenta accreta: a survey of Maternal-Fetal Medicine practitioners. *J Matern Fetal Neonatal Med* 2012; 25: 756–760.
159. Esakoff TF, Handler SJ, Granados JM, Caughey AB. PAMUS: placenta accreta management across the United States. *J Matern Fetal Neonatal Med* 2012; 25: 761–765.
160. Wright JD, Silver RM, Bonanno C, Gaddipati S, Lu YS, Simpson LL, et al. Practice patterns and knowledge of obstetricians and gynecologists regarding placenta accreta. *J Matern Fetal Neonatal Med* 2013; 26: 1602–1609.
161. Cal M, Ayres-de-Campos D, Jauniaux E. International survey of practices used in the diagnosis and management of placenta accreta spectrum disorders. *Int J Gynaecol Obstet* 2018; 140: 307–311.
162. Eller AG, Bennett MA, Sharshiner M, Masheter C, Soisson AP, Dodson M, et al. Maternal morbidity in cases of placenta accrete managed by a multidisciplinary care team compared with standard obstetric care. *Obstet Gynecol* 2011; 117: 331–337.
163. Al-Khan A, Gupta V, Ilesley NP, Mannion C, Koenig C, Bogomol A, et al. Maternal and fetal outcomes in placenta accreta after institution of team-managed care. *Reprod Sci* 2014; 21: 761–771.
164. Publications Committee, Society for Maternal-Fetal Medicine, Belfort MA. Placenta accreta. *Am J Obstet Gynecol* 2010; 203: 430–439.
165. Committee on Obstetric Practice. Committee opinion no. 529: placenta accreta. *Obstet Gynecol* 2012; 120: 207–211.
166. Belfort MA. Indicated preterm birth for placenta accreta. *Semin Perinatol* 2011; 35: 252–256.
167. Robinson BK, Grobman WA. Effectiveness of timing strategies for delivery of individuals with placenta previa and accreta. *Obstet Gynecol* 2010; 116: 835–842.
168. Seet EL, Kay HH, Wu S, Terplan M. Placenta accreta: depth of invasion and neonatal outcomes. *J Matern Fetal Neonatal Med* 2012; 25: 2042–2045.
169. Rac MW, Wells CE, Twickler DM, Moschos E, McIntire DD, Dashe JS. Placenta accreta and vaginal bleeding according to gestational age at delivery. *Obstet Gynecol* 2015; 125: 808–813.
170. Perlman NC, Little SE, Thomas A, Cantonwine DE, Carusi DA. Patient selection for later delivery timing with suspected previa/accreta. *Acta Obstet Gynecol Scand* 2017; 96: 1021–1028.
171. Green L, Knight M, Seeney FM, Hopkinson C, Collins PW, Collis RE, et al. The epidemiology and outcomes of women with postpartum haemorrhage requiring massive transfusion with eight or more units of red cells: a national cross-sectional study. *BJOG* 2016; 123: 2164–2170.
172. Brookfield KF, Goodnough LT, Lyell DJ, Butwick AJ. Perioperative and transfusion outcomes in women undergoing cesarean hysterectomy for abnormal placentation. *Transfusion* 2014; 54: 1530–1536.
173. Paterson-Brown S, Singh C. Developing a care bundle for the management of suspected placenta accreta. *The Obstetrician & Gynaecologist* 2010; 12: 21–27.
174. Knight M, Tuffnell D, Kenyon S, Shakespeare J, Gray R, Kurinczuk JJ, editors on behalf of MBRRACE-UK. Saving Lives, Improving Mothers' Care. Surveillance of Maternal Deaths in the UK 2011–13 and Lessons Learned to Inform Maternity Care from the UK and Ireland Confidential Enquiries into Maternal Deaths and Morbidity 2009–13. Oxford: National Perinatal Epidemiology Unit, University of Oxford; 2015.
175. Paterson-Brown S, Bamber J, on behalf of the MBRRACE-UK haemorrhage chapter writing group. Prevention and treatment of haemorrhage. In Knight M, Kenyon S, Brocklehurst P, Neilson J, Shakespeare J, Kurinczuk JJ editors, on behalf of MBRRACE-UK. Saving Lives, Improving Mothers' Care — Lessons Learned to Inform Future Maternity Care from the UK and Ireland Confidential Enquiries into Maternal Deaths and Morbidity 2009–12. Oxford: National Perinatal Epidemiology Unit, University of Oxford; 2014.
176. Brennan DJ, Schulze B, Chetty N, Crandon A, Petersen SG, Gardener G, et al. Surgical management of abnormally invasive placenta: a retrospective cohort study demonstrating the benefits of a standardized operative approach. *Acta Obstet Gynecol Scand* 2015; 94: 1380–1386.
177. Eller AG, Porter TF, Soisson P, Silver RM. Optimal management strategies for placenta accreta. *BJOG* 2009; 116: 648–654.
178. Hudon L, Belfort MA, Broome DR. Diagnosis and management of placenta percreta: a review. *Obstet Gynecol Surv* 1998; 53: 509–517.
179. Rossetti D, Vitale SG, Bogani G, Rapisarda AM, Gulino FA, Frigerio L. Usefulness of vessel-sealing devices for peripartum hysterectomy: a retrospective cohort study. *Updates Surg* 2015; 67: 301–304.
180. Steins Bisschop CN, Schaap TP, Vogelvang TE, Scholten PC. Invasive placentation and uterus preserving treatment modalities: a systematic review. *Arch Gynecol Obstet* 2011; 284: 491–502.
181. Mei J, Wang Y, Zou B, Hou Y, Ma T, Chen M, et al. Systematic review of uterus-preserving treatment modalities for abnormally invasive placenta. *J Obstet Gynaecol* 2015; 35: 777–782.
182. Teixidor Viñas M, Belli AM, Arulkumaran S, Chandrachan E. Prevention of postpartum hemorrhage and hysterectomy in patients with morbidly adherent placenta: a cohort study comparing outcomes before and after introduction of the Triple-P procedure. *Ultrasound Obstet Gynecol* 2015; 46: 350–355.
183. El Tahan M, Carrillo AP, Moore J, Chandrachan E. Predictors of postoperative hospitalisation in women who underwent the Triple-P Procedure for abnormal invasion of the placenta. *J Obstet Gynaecol* 2018; 38: 71–73.
184. Shazly SA, Badee AY, Ali MK. The use of multiple 8 compression suturing as a novel procedure to preserve fertility in patients with placenta accreta: case series. *Aust N Z J Obstet Gynaecol* 2012; 52: 395–399.
185. Huang G, Zhou R, Hu Y. A new suture technique for cesarean delivery complicated by hemorrhage in cases of placenta previa accreta. *Int J Gynaecol Obstet* 2014; 124: 262–263.
186. Kaplano\_glu M, Kaplano\_glu DK, Koyuncu O. A different approach to placenta previa accreta: intrauterine gauze compress combined B-Lynch uterine compression suture. *Clin Exp Obstet Gynecol* 2015; 42: 53–56.
187. El Gelany SA, Abdelraheim AR, Mohammed MM, Gad El-Rab MT, Yousef AM, Ibrahim EM, et al. The cervix as a natural tamponade in postpartum hemorrhage caused by placenta previa and placenta previa accreta: a prospective study. *BMC Pregnancy Childbirth* 2015; 15: 295.
188. Tam Tam KB, Dozier J, Martin JN Jr. Approaches to reduce urinary tract injury during management of placenta accreta, increta, and percreta: a systematic review. *J Matern Fetal Neonatal Med* 2012; 25: 329–334.

189. Grace Tan SE, Jobling TW, Wallace EM, McNeillage LJ, Manolitsas T, Hodges RJ. Surgical management of placenta accreta: a 10-year experience. *Acta Obstet Gynecol Scand* 2013; 92: 445–450.
190. Woldu SL, Ordonez MA, Devine PC, Wright JD. Urologic considerations of placenta accreta: a contemporary tertiary care institutional experience. *Urol Int* 2014; 93: 74–79.
191. Norris BL, Everaerts W, Posma E, Murphy DG, Umstad MP, Costello AJ, et al. The urologist's role in multidisciplinary management of placenta percreta. *BJU Int* 2016; 117: 961–965.
192. Matsubara S, Kuwata T, Usui R, Watanabe T, Izumi A, Ohkuchi A, et al. Important surgical measures and techniques at cesarean hysterectomy for placenta previa accreta. *Acta Obstet Gynecol Scand* 2013; 92: 372–377.
193. Shabana A, Fawzy M, Refaie W. Conservative management of placenta percreta: a stepwise approach. *Arch Gynecol Obstet* 2015; 291: 993–998.
194. Clausen C, Lönn L, Langhoff-Roos J. Management of placenta percreta: a review of published cases. *Acta Obstet Gynecol Scand* 2014; 93: 138–143.
195. Sentilhes L, Ambroselli C, Kayem G, Provansal M, Fernandez H, Perrotin F, et al. Maternal outcome after conservative treatment of placenta accreta. *Obstet Gynecol* 2010; 115: 526–534.
196. Fox KA, Shamshirsaz AA, Carusi D, Secord AA, Lee P, Turan OM, et al. Conservative management of morbidly adherent placenta: expert review. *Am J Obstet Gynecol* 2015; 213: 755–760.
197. Lin K, Qin J, Xu K, Hu W, Lin J. Methotrexate management for placenta accreta: a prospective study. *Arch Gynecol Obstet* 2015; 291: 1259–1264.
198. Legendre G, Zoulovits FJ, Kinn J, Senthiles L, Fernandez H. Conservative management of placenta accreta: hysteroscopic resection of retained tissues. *J Minim Invasive Gynecol* 2014; 21: 910–913.
199. Mazzoni I, Favilli A, Grasso M, Horvath S, Gerli S. Is the cold loop hysteroscopic technique a myometrial sparing treatment for placenta accreta residuals in a puerperal uterus? *J Matern Fetal Neonatal Med* 2016; 29: 1613–1616.
200. Bai Y, Luo X, Li Q, Yin N, Fu X, Zhang H, et al. High-intensity focused ultrasound treatment of placenta accreta after vaginal delivery: a preliminary study. *Ultrasound Obstet Gynecol* 2016; 47: 492–498.
201. Judy AE, Lyell DJ, Druzin ML, Dorigo O. Disseminated intravascular coagulation complicating the conservative management of placenta percreta. *Obstet Gynecol* 2015; 126: 1016–1018.
202. Teixidor Viñas M, Chandraharan E, Moneta MV, Belli AM. The role of interventional radiology in reducing haemorrhage and hysterectomy following caesarean section for morbidly adherent placenta. *Clin Radiol* 2014; 69: e345–351.
203. Bouvier A, Sentilhes L, Thouveny F, Bouet PE, Gillard P, Willoteaux S, et al. Planned caesarean in the interventional radiology cath lab to enable immediate uterine artery embolization for the conservative treatment of placenta accreta. *Clin Radiol* 2012; 67: 1089–1094.
204. Dilauro MD, Dason S, Athreya S. Prophylactic balloon occlusion of internal iliac arteries in women with placenta accreta: literature review and analysis. *Clin Radiol* 2012; 67: 515–520.
205. Clausen C, Stensballe J, Albrechtsen CK, Hansen MA, Lönn L, Langhoff-Roos J. Balloon occlusion of the internal iliac arteries in the multidisciplinary management of placenta percreta. *Acta Obstet Gynecol Scand* 2013; 92: 386–391.
206. D'Souza DL, Kingdom JC, Amsalem H, Beecroft JR, Windrim RC, Kachura JR. Conservative management of invasive placenta using combined prophylactic internal iliac artery balloon occlusion and immediate postoperative uterine artery embolization. *Can Assoc Radiol J* 2015; 66: 179–184.
207. Chou MM, Kung HF, Hwang JI, Chen WC, Tseng JJ. Temporary prophylactic intravascular balloon occlusion of the common iliac arteries before cesarean hysterectomy for controlling operative blood loss in abnormal placentation. *Taiwan J Obstet Gynecol* 2015; 54: 493–498.
208. Duan XH, Wang YL, Han XW, Chen ZM, Chu QJ, Wang L, et al. Caesarean section combined with temporary aortic balloon occlusion followed by uterine artery embolisation for the management of placenta accreta. *Clin Radiol* 2015; 70: 932–937.
209. Wei X, Zhang J, Chu Q, Du Y, Xing N, Xu X, et al. Prophylactic abdominal aorta balloon occlusion during caesarean section: a retrospective case series. *Int J Obstet Anesth* 2016; 27: 3–8.
210. Wu Q, Liu Z, Zhao X, Liu C, Wang Y, Chu Q, et al. Outcome of Pregnancies After Balloon Occlusion of the Infrarenal Abdominal Aorta During Caesarean in 230 Patients With Placenta Praevia Accreta. *Cardiovasc Intervent Radiol* 2016; 39: 1573–1579.
211. Xie L, Wang Y, Luo FY, Man YC, Zhao XL. Prophylactic use of an infrarenal abdominal aorta balloon catheter in pregnancies complicated by placenta accreta. *J Obstet Gynaecol* 2017; 37: 557–561.
212. Wang YL, Duan XH, Han XW, Wang L, Zhao XL, Chen ZM, et al. Comparison of temporary abdominal aortic occlusion with internal iliac artery occlusion for patients with placenta accreta — a non-randomised prospective study. *Vasa* 2017; 46: 53–57.
213. Ikeda T, Sameshima H, Kawaguchi H, Yamauchi N, Ikenoue T. Tourniquet technique prevents profuse blood loss in placenta accrete cesarean section. *J Obstet Gynaecol Res* 2005; 31: 27–31.
214. Meng JL, Gong WY, Wang S, Ni XJ, Zuo CT, Gu YZ. Twotourniquet sequential blocking as a simple intervention for hemorrhage during cesarean delivery for placenta previa accreta. *Int J Gynaecol Obstet* 2017; 138: 361–362.
215. Iwata A, Murayama Y, Itakura A, Baba K, Seki H, Takeda S. Limitations of internal iliac artery ligation for the reduction of intraoperative hemorrhage during cesarean hysterectomy in cases of placenta previa accreta. *J Obstet Gynaecol Res* 2010; 36: 254–259.
216. Bishop S, Butler K, Monaghan S, Chan K, Murphy G, Edozien L. Multiple complications following the use of prophylactic internal iliac artery balloon catheterisation in a patient with placenta percreta. *Int J Obstet Anesth* 2011; 20: 70–73.
217. Gagnon J, Boucher L, Kaufman I, Brown R, Moore A. Iliac artery rupture related to balloon insertion for placenta accreta causing maternal hemorrhage and neonatal compromise. *Can J Anaesth* 2013; 60: 1212–1217.
218. Teare J, Evans E, Belli A, Wendler R. Sciatic nerve ischaemia after iliac artery occlusion balloon catheter placement for placenta percreta. *Int J Obstet Anesth* 2014; 23: 178–181.
219. Matsueda S, Hidaka N, Kondo Y, Fujiwara A, Fukushima K, Kato K. External iliac artery thrombosis after common iliac artery balloon occlusion during cesarean hysterectomy for placenta accreta in cervico-isthmic pregnancy. *J Obstet Gynaecol Res* 2015; 41: 1826–1830.
220. Salim R, Chulski A, Romano S, Garmi G, Rudin M, Shalev E. Precesarean prophylactic balloon catheters for suspected placenta accreta: A randomized controlled trial. *Obstet Gynecol* 2015; 126: 1022–1028.



This guideline was produced on behalf of the Royal College of Obstetricians and Gynaecologists by: Professor ERM Jauniaux FRCOG, London (Lead Developer); Professor Z Alfirevic FRCOG, Liverpool, UK; Mr AG Bhide FRCOG, London, UK; Professor MA Belfort, Baylor College of Medicine, Houston, Texas, USA; Professor GJ Burton, University of Cambridge, UK; Professor SL Collins MRCOG, Oxford, UK; Dr S Dornan, Royal Jubilee Maternity Hospital, Belfast, UK; Mr D Jurkovic FRCOG, London, UK; Professor G Kayem, Armand–Trousseau and Louis–Mourier University Hospitals, Paris, France; Professor J Kingdom, Mount Sinai, Toronto University, Canada; Professor R Silver, University of Utah, Salt Lake City, Utah, USA; Professor L Sentilhes, University Hospital Angers, France and peer reviewed by: Professor ML Brizot, University of São Paulo, São Paulo, Brazil; Dr G Calí MSIEOG, ARNAS Civico Hospital, Palermo, Italy; Professor J Dashe, University of Texas Southwestern Medical Center, Dallas, TX, USA; Professor O Erez, Soroka University Medical Center, Beer Sheva, Israel; Dr D Fraser FRCOG, Norwich; Dr F Forlani, University Hospital «Paolo Giaccone», Palermo, Italy; Dr J Hasegawa, St. Marianna University School of Medicine, Kawasaki, Kanagawa, Japan; Dr YY Hu, Sichuan University, Chengdu, Sichuan, China; Dr N Lucas, Obstetric Anaesthetists' Association, London; Professor P Martinelli, Università di Napoli Federico II, Naples, Italy; Princess Royal Maternity Invasive Placenta Team, London; RCOG Women's Network; Professor SC Robson MRCOG, FRCP, Newcastle University; Royal College of Anaesthetists; Dr R Salim, Emek Medical Center, Afula, Israel; Professor RM Silver, The University of Utah, Salt Lake City, UT, USA; Dr JT Thomas FRANZCOG, CMFM, Mater Mothers' Hospital, Brisbane, Australia; The UK Vasa Praevia Raising Awareness Trust and the International Vasa Previa Foundation; Mr N Thomson, Society and College of Radiographers, London; Dr M Tikkanen, Women's Clinic, Helsinki University Hospital Finland, Helsinki, Finland; Dr SG Vitale, University of Catania, Catania, Italy.

[Correction added on 21 February 2019, after first online publication: SG Vitale has been added to peer reviewers.]

Committee lead reviewers were: Dr A McKelvey MRCOG, Norwich; and Mr RJ Fernando FRCOG, London

The chairs of the Guidelines Committee were: Dr MA Ledingham MRCOG, Glasgow<sup>1</sup>; Dr B Magowan FRCOG, Melrose<sup>1</sup>; and Dr AJ Thomson MRCOG, Paisley<sup>2</sup>.

<sup>1</sup>co-chairs from June 2018 <sup>2</sup>until May 2018.

All RCOG guidance developers are asked to declare any conflicts of interest. A statement summarising any conflicts of interest for this guideline is available from: <https://www.rcog.org.uk/en/guidelines-research-services/guidelines/gtg27a/>.

The final version is the responsibility of the Guidelines Committee of the RCOG.

The guideline will be considered for update 3 years after publication, with an intermediate assessment of the need to update 2 years after publication.

#### DISCLAIMER

The Royal College of Obstetricians and Gynaecologists produces guidelines as an educational aid to good clinical practice. They present recognised methods and techniques of clinical practice, based on published evidence, for consideration by obstetricians and gynaecologists and other relevant health professionals. The ultimate judgement regarding a particular clinical procedure or treatment plan must be made by the doctor or other attendant in the light of clinical data presented by the patient and the diagnostic and treatment options available.

This means that RCOG Guidelines are unlike protocols or guidelines issued by employers, as they are not intended to be prescriptive directions defining a single course of management. Departure from the local prescriptive protocols or guidelines should be fully documented in the patient's case notes at the time the relevant decision is taken.

## Правила подачі та оформлення статей

Авторська стаття направляється до редакції електронною поштою у форматі MS Word. Стаття супроводжується офіційним направленням від установи, в якій була виконана робота, з візою керівництва (наукового керівника), завіреною круглою печаткою установи, експертним висновком про можливість відкритої публікації, висновком етичного комітету установи або національної комісії з біоетики. На останній сторінці статті мають бути власноручні підписи всіх авторів та інформація про відсотковий внесок у роботу кожного з авторів.

Оригінали супровідних документів у вигляді сканованих копій вищезазначених документів і першої (титульної) сторінки статті з візою керівництва, печаткою установи і підписами всіх авторів у форматі Adobe Acrobat (\*.pdf) надсилаються на електронну адресу редакції.

Статті приймаються українською або англійською мовами.

**Структура матеріалу:** вступ (стан проблеми за даними літератури не більше ніж 5–7-річної давності); мета, завдання, матеріали та методи; результати дослідження та їх обговорення (висвітлення статистично опрацьованих результатів дослідження); висновки; перспективи подальших досліджень у даному напрямку; список літератури (два варіанти); реферати українською, англійською та російською мовами.

**Реферат** є незалежним від статті джерелом інформації, коротким і послідовним викладенням матеріалу публікації за основними розділами і має бути зрозумілим без самої публікації. Його обсяг має бути 250–350 слів. Обов'язково подаються ключові слова (від 3 до 8 слів) у порядку значущості. Реферат до оригінальної статті повинен мати структуру, що повторює структуру статті: мета дослідження; матеріали і методи; результати; висновки; ключові слова. Усі розділи у рефераті мають бути виділені в тексті жирним шрифтом. Для інших статей (огляд, лекція, клінічний випадок тощо) реферат повинен включати короткий виклад основної концепції статті та ключові слова.

**Оформлення статті.** На першій сторінці зазначаються: індекс УДК ліворуч, ініціали та прізвища авторів, назва статті, назва установ, де працюють автори та виконувалось дослідження, місто, країна. За умови проведення досліджень із залученням будь-яких матеріалів людського походження, в розділі «Матеріали і методи» автори повинні зазначити, що дослідження проводилися відповідно до стандартів біоетики, були схвалені етичним комітетом установи або національною комісією з біоетики. Те саме стосується і досліджень за участю лабораторних тварин.

**Наприклад:** «Дослідження виконані відповідно до принципів Гельсінської Декларації. Протокол дослідження ухвалений Локальним етичним комітетом всіх зазначених у роботі установ. На проведення досліджень було отримано інформовану згоду батьків дітей (або їхніх опікунів)»; «Під час проведення експериментів із лабораторними тваринами всі біоетичні норми та рекомендації були дотримані».

Кількість ілюстрацій (рисунки, схеми, діаграми, фото) має бути мінімальною. Діаграми, графіки, схеми будуються у програмах Word або Excel; фотографії повинні мати один із наступних форматів: PDF, TIFF, PSD, EPS, AI, CDR, QXD, INDD, JPG (150–600 dpi).

Таблиці та рисунки розташовують у тексті статті одразу після першого згадування. У підпису до рисунку наводять його назву, розшифровують усі умовні позначки (цифри, літери, криві тощо). Таблиці мають бути оформлені відповідно до вимог ДАК, бути компактними, пронумерованими, мати назву. Номери таблиць, їхні заголовки і цифрові дані, оброблені статистично, повинні точно відповідати наведеним у тексті статті.

**Оформлення списку літератури.** Посилання на літературні джерела у тексті позначаються цифрами у квадратних дужках та відповідають нумерації у списку літератури. **Статті зі списком літературних джерел у вигляді посилань на кожній сторінці або кінцевих посилань не приймаються.**

Літературні джерела наводяться одразу після тексту статті, джерела розташовуються за англійським алфавітом. Згідно з Наказом МОН України №40 від 12.01.2017 р. «Про затвердження вимог до оформлення дисертацій» оформлення списку літератури здійснюється відповідно стилю APA (American Psychological Association style), що може використовуватися у дисертаційних роботах.

Кириличні джерела (на українській та російській мовах) наводяться латиницею у тому написанні, як вони зазначені та реєструються на англійських сторінках сайтів журналів. Якщо джерело не має назви англійською мовою — воно наводиться у транслітерації. Таке оформлення списку літератури необхідно для аналізу статті та посилань на авторів у міжнародних наукометричних базах даних, підвищення індексу цитування авторів.

**Приклади оформлення літературних джерел:**

Author AA, Author BB, Author CC. (2005). Title of the article. Title of Journal. 10(2);3:49–53.

Author AA, Author BB, Author CC. (2005). Title of the article. Title of Journal. 10(2);3:49–53. [Автор AA, Автор BB, Автор CC. (2005). Назва журналу. 10(2);3:49–53].

Author AA, Author BB, Author CC. (2006). Title of the book. City: Publisher: 256.

Author AA, Author BB, Author CC. (2006). Title of the book. City: Publisher: 256. [Автор AA, Автор BB, Автор CC. (2005). Назва книжки. Місто: Видавець: 256].

У тексті статті допускаються загальноприйняті скорочення, а також авторські скорочення, які обов'язково розшифровуються у тексті при першому згадуванні та залишається незмінними по всьому тексту. У кінці статті автори мають заявити про наявність будь-яких конкуруючих фінансових інтересів щодо написання статті. Зазначення конфлікту інтересів або його відсутності у статті є обов'язковим.

Стаття закінчується відомостями про всіх авторів. Зазначаються прізвище, ім'я, по батькові (повністю), вчений ступінь, вчене звання, посада в установі/установах, робоча адреса, робочий телефон, адресу електронної пошти та ідентифікатор ORCID (<https://orcid.org/register>). Автор, відповідальний за зв'язок із редакцією, надає свій мобільний/контактний номер телефону.

Відповідальність за достовірність та оригінальність наданих матеріалів (фактів, цитат, прізвищ, імен, результатів досліджень тощо) несуть автори.

Редакція забезпечує рецензування статей, виконує спеціальне та літературне редагування, залишає за собою право скорочувати обсяг статей. Відмова авторам у публікації статті може здійснюватися без пояснення причин і не вважається негативним висновком щодо наукової та практичної значущості роботи.

**Статті, оформлені без дотримання правил, не розглядаються і не повертаються авторам.**

*Редколегія*

## ЗАПРОШУЄМО АВТОРІВ НАУКОВИХ СТАТЕЙ ДО СПІВПРАЦІ ПУБЛІКАЦІЯ БЕЗКОШТОВНА

**Видавництво ТОВ «Група компаній МедЕксперт»** випускає журнали для лікарів різних спеціальностей. Ми створюємо видання європейського зразка з інноваційним для України підходом до формування наповнення кожного випуску і висвітлення профільної тематики. Нашими експертами є не лише визнані українські вчені, але й провідні фахівці країн Балтії, Польщі, Великої Британії, Молдови, Франції, Італії, Туреччини, Ізраїлю, Китаю та інших. Усі наші журнали видаються великими накладками, доступні для читачів і мають авторитет у фаховому середовищі. Кожен з них надійно закріпив за собою позиції кращого у спеціалізованих рейтингах.

### «Сучасна педіатрія. Україна»



### «Хірургія дитячого віку. Україна»



### «Український журнал Перинатологія і педіатрія»



### «Український журнал Здоров'я жінки»



**Всі журнали включені у категорію «Б» Переліку наукових фахових видань України, у яких можуть публікуватися результати дисертаційних робіт на здобуття наукових ступенів доктора і кандидата наук.**

Визнанням авторитетності наших журналів є те, що всі вони входять у міжнародні наукометричні бази. Статтям присвоюється цифровий ідентифікатор об'єкта DOI.